Plastic Surgery Emergencies

Principles and Techniques

Jamal M. Bullocks Patrick W. Hsu Shayan A. Izaddoost Larry H. Hollier, Jr.

Second Edition

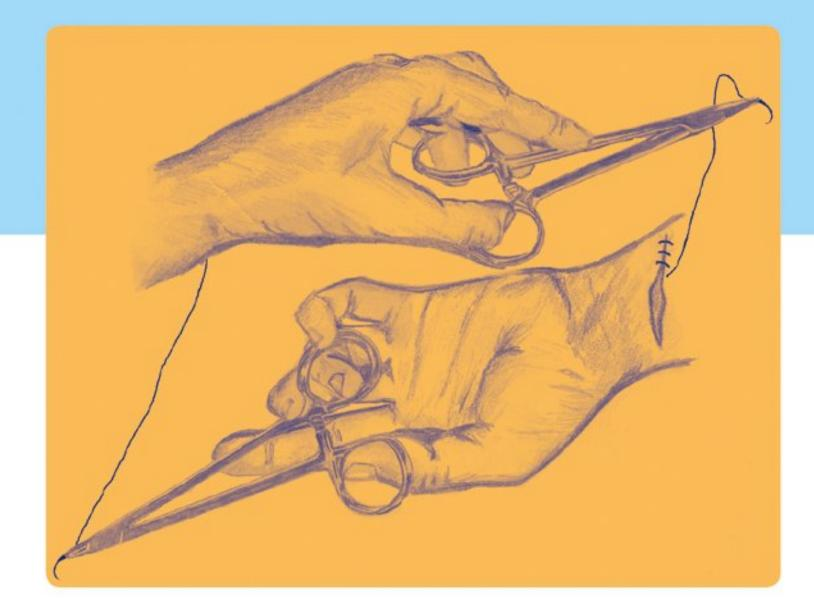





Plastic Surgery Emergencies

Principles and Techniques

Second Edition

Jamal M. Bullocks, MD, FACS Chief Plastic Surgery Department Kelsey-Sybold Clinic Clinical Assistant Professor Division of Plastic Surgery Baylor College of Medicine Houston, Texas, USA

Patrick W. Hsu, MD, FACS **Private Practice** Memorial Plastic Surgery Houston, Texas, USA

Shayan A. Izaddoost, MD, PhD, FACS Chief of Plastic Surgery Ben Taub Hospital Associate Professor of Surgery Baylor College of Medicine Program Director Integrated Residency in Plastic and **Reconstructive Surgery** Associate Professor of Molecular and Cellular Biology Baylor College of Medicine Houston, Texas, USA

Larry H. Hollier, Jr., MD, FACS, FAAP Chief Plastic Surgery Service Texas Children's Hospital Chief of Plastic Surgery Baylor College of Medicine Baron Hardy Chair and Professor Plastic Surgery and Pediatrics and Orthopedics Baylor College of Medicine Houston, Texas, USA

Thieme New York • Stuttgart • Delhi • Rio de Janeiro

Executive Editor: Timothy Hiscock Managing Editor: Elizabeth Palumbo Director, Editorial Services: Mary Jo Casey Production Editor: Torsten Scheihagen International Production Director: Andreas Schabert International Marketing Director: Fiona Henderson International Sales Director: Louisa Turrell Director of Sales, North America: Mike Roseman Senior Vice President and Chief Operating Officer: Sarah Vanderbilt

President: Brian D. Scanlan

Library of Congress Cataloging-in-Publication Data

Names: Bullocks, Jamal M., author.

Title: Plastic surgery emergencies / Jamal M. Bullocks, MD, FACS, Chief,

Plastic Surgery Department, Kelsey-Seybold Clinic, Clinical Assistant

Professor, Division of Plastic Surgery, Baylor College of Medicine,

Houston, TX [and three others].

Description: Second edition. | New York, NY: Thieme Medical Publishers,

Inc., [2016] | Revision of: Plastic surgery emergencies / Jamal M.

Bullocks ... [et al.]. c2008.

Identifiers: LCCN 2016016016 (print) | LCCN

2016016879 (ebook) | ISBN

9781626231153 (print) | ISBN 9781626231160 (eISBN) | ISBN 9781626231160

(e-book)

Subjects: LCSH: Surgery, Plastic. | Surgical emergencies. Classification: LCC RD118.P5363 2016 (print) | LCC RD118 (ebook) | DDC

617.9/52--dc23

LC record available at https://lccn.loc.gov/2016016016

© 2017 Thieme Medical Publishers, Inc.

Thieme Publishers New York 333 Seventh Avenue, New York, NY 10001 USA +1 800 782 3488, customerservice@thieme.com

Thieme Publishers Stuttgart Rüdigerstrasse 14, 70469 Stuttgart, Germany +49 [0]711 8931 421, customerservice@thieme.de

Thieme Publishers Delhi A-12, Second Floor, Sector-2, Noida-201301 Uttar Pradesh, India +91 120 45 566 00, customerservice@thieme.in

Thieme Publishers Rio de Janeiro, Thieme Publicações Ltda. Edifício Rodolpho de Paoli, 25º andar Av. Nilo Peçanha, 50 – Sala 2508 Rio de Janeiro 20020-906, Brasil Important note: Medicine is an ever-changing science undergoing continual development. Research and clinical experience are continually expanding our knowledge, in particular our knowledge of proper treatment and drug therapy. Insofar as this book mentions any dosage or application, readers may rest assured that the authors, editors, and publishers have made every effort to ensure that such references are in accordance with the state of knowledge at the time of production of the book.

Nevertheless, this does not involve, imply, or express any guarantee or responsibility on the part of the publishers in respect to any dosage instructions and forms of applications stated in the book. Every user is requested to examine carefully the manufacturers' leaflets accompanying each drug and to check, if necessary in consultation with a physician or specialist, whether the dosage schedules mentioned therein or the contraindications stated by the manufacturers differ from the statements made in the present book. Such examination is particularly important with drugs that are either rarely used or have been newly released on the market. Every dosage schedule or every form of application used is entirely at the user's own risk and responsibility. The authors and publishers request every user to report to the publishers any discrepancies or inaccuracies noticed. If errors in this work are found after publication, errata will be posted at www.thieme. com on the product description page.

Some of the product names, patents, and registered designs referred to in this book are in fact registered trademarks or proprietary names even though specific reference to this fact is not always made in the text. Therefore, the appearance of a name without designation as proprietary is not to be construed as a representation by the publisher that it is in the public domain.



+55 21 3172-2297 / +55 21 3172-1896

Cover design: Thieme Publishing Group Typesetting by DiTech Process Solutions

Printed in India by Replika Press Pvt. Ltd. 5 4 3 2 1

ISBN 978-1-62623-115-3

Also available as an e-book: eISBN 978-1-62623-116-0 This book, including all parts thereof, is legally protected by copyright. Any use, exploitation, or commercialization outside the narrow limits set by copyright legislation, without the publisher's consent, is illegal and liable to prosecution. This applies in particular to photostat reproduction, copying, mimeographing, preparation of microfilms, and electronic data processing and storage. It is with great pleasure that I dedicate the newest edition of our text to our senior author, Dr. Samuel Stal. Sam died several years ago after a lengthy illness. He would have been most pleased to see that this work has stood the test of time. Sam was a surgeon who dedicated his life to the treatment of children. He was passionate about teaching and passing on all that he had learned through the years. He was a mentor to all of us who worked with him on this book and he was instrumental in seeing the first edition through to publication. I know that I can speak for all of my coauthors, and thank Sam for being the person that he was—an excellent teacher, but first and foremost, a kindhearted and caring man.

-Larry H. Hollier, MD



Contents

	Foreword	ix
	Preface	xi
	Acknowledgments	xi
	List of Abbreviations	xiii
1	Wound Management	1
2	Anesthesia and Wound Closure	8
3	Pressure Sores	16
4	Bite Wounds	20
5	Burns and Frostbite	32
6	General Assessment and Management of Facial Trauma	63
7	Facial Lacerations	76
8	Orbit and Zygoma Fractures	88
9	Nasal and Naso-Orbital-Ethmoid (NOE) Fractures	99
10	Frontal Sinus Fractures	109
11	Mandibular Fractures	114
12	Examination of Hand Injuries	126
13	Anesthesia and Splinting of the Hand and Wrist	138
14	Hand and Wrist Fractures and Dislocations	148
15	Hand Infections and Injection Injuries	174
16	Hand and Forearm Tendon Injuries	
	Hand Vascular Injuries and Digit Amputations	
18	Upper Extremity Peripheral Nerve Injuries	217
	Upper Extremity Compartment Syndrome	
20	Postoperative Evaluation of Free Flap Reconstructions	
21	The Postoperative Aesthetic Patient	
22	*	252
	Index	256

vii

Foreword from the First Edition

"The man who graduates today and stops learning tomorrow is uneducated the day after."

-Newton D. Baker Jr.

When I was asked to write a foreword for this book *Plastic Surgery Emergencies*, I must confess, my first thought was, "Is another book truly necessary?" But after reading it, I am both honored and flattered by the request. The browser might first question if this relatively small book fulfills a need, and second ask if it fulfills the need well. The answer to both questions is a resounding "Yes."

With the body of medical knowledge doubling every 5 years or so, the information that must either have been learned or be readily available and understandable to both the young as well as the experienced plastic surgeon continues to increase exponentially. This book distills present knowledge into an easily readable guide to almost any emergency a plastic surgeon might face who is on call in the emergency room, or responding to a late-night/early-morning call from the hospital relating to a postoperative patient.

The authors, who are general plastic surgeons and specialists from the Division of Plastic Surgery here at the Baylor College of Medicine, have culled information from their own surgical experiences, as well as a wide variety of outside sources. They have condensed this knowledge into a small, handy volume, which could easily be read either at one's leisure or immediately prior to assuming the care of a patient. It would be difficult to find an injury or complicaring emergency room call. There are many references to the general principles of treatments—those learned in residency training and in the early years of practice that have stood the test of time. The ability of the surgeon to present an organized treatment plan and then carry it out expeditiously will instill confidence in the patient and the health care personnel involved in the treatment of these patients. The format of the book is conducive to allowing readers to add both personal and technical notes, which will serve them well in the treatment of future patients with similar injuries.

I would be remiss if I didn't call special attention to the lead author, Dr. Jamal M. Bullocks, whose ability and youthful enthusiasm has amalgamated the thoughts and experience of the other authors into a volume that will find great value for all plastic surgeons as well as general surgeons and emergency room physicians.

To those older plastic surgeons who may believe that they have already learned the answers to most of the problems presenting to the plastic surgeon on call, I respectfully suggest that although the problems that presented a decade or two ago may be the same, the answers (i.e., treatment) today may be different. It is to that difference that we are indebted to the authors of this book for their effort and time in providing us with concise

tion from a plastic surgery operation whose emergency treatment is not covered in this book. The authors have detailed the specifics in terms of differential diagnosis and the corrective steps necessary to fulfill the responsibilities of a plastic surgeon answe-

and practical answers.

Melvin Spira, MD, DDS Division of Plastic Surgery Department of Surgery Baylor College of Medicine

Preface

The goal in creating *Plastic Surgery Emergen*cies is to provide a quick reference guide for health care providers to rapidly assess, triage, and treat patients with problems that are commonly referred to the plastic surgeon. The first version targeted acute care scenarios commonly seen in the emergency department of acutely injured facial and hand trauma patients, as well as patients sustaining a variety of soft-tissue injuries from varying mechanisms of trauma, including burns. This new edition provides the reader with additional content, including added chapters, photos, and sections which will expand the book's audience to outpatient and hospitalbased physicians caring for chronically ill patients with wounds. The information presented will prove significantly beneficial to plastic surgeons, otolaryngologists, dermatologists, pediatricians, family practice, and

hospitalist and emergency room physicians for treating and triaging patients in the acute and chronic disease setting. Ultimately, the aim is to demystify simple problems that present to these providers and elucidate scenarios that require a higher level of care or follow-up with a plastic surgeon. Our intended audience additionally extends to residents and students training in these fields who experience these encounters as consultations and during on-call activity.

The outline format was preserved with truncated introductory vernacular to confer direct mechanisms for instructions on how to work up, categorize, and initiate the first level of treatment. We hope that this focused and simplified presentation with instructive illustrations, charts, and diagrams will provide a single-source reference in a convenient pocket-sized format.

Acknowledgments

Plastic Surgery Emergencies is a collection of the collaborative knowledge and experience of all the affiliated and full-time faculty of the Division of Plastic Surgery in the Michael E. Debakey Department of Surgery at Baylor College of Medicine. The authors would also like to express their gratitude to the residents, staff, and institutions of the Texas Medical Center for their support in the completion of this work.

Illustrator: Mike de la Flor **Cover Illustrator:** Cara Ryan Downey, MD

xi

List of Abbreviations

ABCsairway, breathing, and circulationABCsairway, breathing, and circulationABCsacute compressive optic neuropathyACONacute compressive optic neuropathyACSabdominal compartment syndromeAFibattial fibrillationAPanteroposteriorAPBabductor pollicis brevisAPDafferent pupillary defectAPLabductor pollicis longusAPTTactivated PTTASAaspirinBPblood pressureBSAbody surface areaBSAAbody surface areaBSAAbody surface areaBSABbody surface areaCKcreatine kinaseCMCcarpometacarpalCMLcarpometacarpalCMLcarpometacarpalCMLcarpometacarpalCMLcarpometacarpalCMCcompath tomographyCVPcentral venous pressureCSFcerebrospinal fluidCspinecervical spineCTcompath tomographyCVPcentral venous pressureCXRchest X-rayDSIdorsal interphalangealDICdistal radioulnarDICdegenerative joint diseaseDRUdegenerative joint diseaseDRUdesen carpi radialis longusEELestinase carpi radialis longusEELextensor adigit mininiEELextensor adigit mininiEELextensor adigit minisiEDCextensor adigits longus <t< th=""><th>3D</th><th>three-dimensional</th></t<>	3D	three-dimensional
ABGsarterial blood gasesACONacute compressive optic neuropathyACSabdominal compartment syndromeAFbatrial fibrillationAPanteroposteriorAPDafferent pupillary defectAPLabductor policis brevisAPDafferent pupillary defectAPLabductor policis longusAPTTactivated PTTASAaspirinBPblood pressureBSAbody surface areaBSABbody surface areaCBCcomplete blood countChem-7a basic metabolic panelCMLcarpometacarpalCMLcarpometacarpalCMLcarpometacarpalCMLcarpometacarpalCMLcarpometacarpalCMLcomplete blood countCSFcerebrospinal fluidC-spinecerebrospinal fluidC-spinecerebrospinal fluidCCRdisal interphalangealDICdistal interphalangealDICdistal interphalangealDIPdistal interphalangealDIPdegenerative joint diseaseDRUdistal radioulnarDVTdegenerative joint diseaseDRUextensor carpi radialis longusECRextensor carpi radialis longusECRextensor carpi radialis longusECRextensor digiti minimiEPPextensor digiti minimiEPPextensor digiti minimiEPPextensor digiti minimiEPPextensor digiti minimi </td <td></td> <td></td>		
ACONacute compressive optic neuropathyACSabdominal compartment syndromeAFibatrial fibrillationAPanteroposteriorAPBabductor policis brevisAPDafferent pupillary defectAPLabductor policis longusAPTTactivated PTTASAaspirinBPblood pressureBSAbody surface areaBSABbody surface areaBSABbody surface areaBSABbody surface areaCMCcomplete blood countChem-7a basic metabolic panelCKcreatine kinaseCMLcarpometacarpalCMLcarpometacarpal ligamentCNcraail nerveCOPDchronic obstructive pulmonary diseaseCRFcerebrospinal fluidC-spinecervical spineCTcomputed tom ographyCVPcentral venous pressureCXRchest X-rayD5 1/2NS5%dextrose in 0.45%normal salineDICdisseminated intravascular coagulationDIEAPdeep inferior epigastric artery perforator flapDISIdorsal intercalated segment instabilityDDdegenerative joint diseaseCRLextensor carpi radialis longusEDLestimated floraditis longusEDLestimated floraditis longusEDLextensor carpi radialis longusEDCextensor carpi radialis longusEDCextensor carpi radialis longusEDKextensor carpi radialis longus </td <td></td> <td></td>		
ACSabdominal compartment syndromeAFibatrial fibrillationAPBanteroposteriorAPBabductor pollicis brevisAPDafferent pupillary defectAPLabductor pollicis longusAPTTactivated PTTASAaspirinBPblood pressureBSAbody surface areaBSABbody surface area burnedCBCcomplete blood countChem-7a basic metabolic panelCKcreatine kinaseCMLcarpometacarpalCMLcarpometacarpalCMLcarpometacarpalCMLcarpometacarpalCMLcarpometacarpalCMPC-reactive proteinCSFcerebrospinal fluidC-spinecervical spineCTcomputed tomographyCVPcentral venous pressureCXRchest X-rayD5 1/2NS5%dextrose in 0.45%normal salineDICdisal interphalangealDISIdorsal intercalated segment instabilityDDDdege inferior epigastric artery perforator flapDPdistal radioulnarDVTdece venous thrombosisEELestimated blood lossECRBextensor carpi radialis longusECQextensor digiti mininiEDCextensor digiti mininiEDCextensor digiti mininiEDCextensor digiti mininiEDCextensor digiti mininiEDCextensor digiti mininiEDMextensor pollicis brevis </td <td></td> <td></td>		
AFibatrial fibrillationAPanteroposteriorAPBadductor policis brevisAPDafferent pupillary defectAPLabductor policis longusAPTTactivated PTTASAaspirinBPblood pressureBSAbody surface areaBSABbody surface areaBSABbody surface areaBSABbody surface areaCBCcomplete blood countChem-7a basic metabolic panelCKcreatine kinaseCMCcarpom etacarpal ligam entCNcranial nerveCOPDchronic obstructive pulmonary diseaseCRFcerebrospinal fluidC-spinecertive proteinCSFcertal venous pressureCXRchest X-rayDS 1/2NSS%dextrose in 0.45%normal salineDICdisseminated intravascular coagulationDIEAPdeep inferior epigatric artery perforator flapDIDdegenerative joint diseaseDRUdistal radioulnarDVTdeep venous thrombosisEBLestimated blood lossECRLextensor carpi radialis longusECUextensor carpi radialis brevisECRLextensor digiti minimiEPMetectromyogramENLAeuteric mixture of local anestheticsEBLestimated blood lossECRextensor digiti minimiEPMextensor policis brevisERGextensor policis longusERGextensor policis longus </td <td></td> <td></td>		
APanteroposteriorAPBabductor policis brevisAPDafferent pupilary defectAPLabductor policis longusAPTTactivated PTTASAaspirinBPblood pressureBSAbody surface areaBSABbody surface area burnedCBCcom plete blood countChem-7a basic metabolic panelCKcreatine kinaseCMCcarpometacarpalCMLcarpometacarpalCMLcarpometacarpalCMLcarpometacarpalCMLcarpometacarpalCMCcreatine kinaseCPDchronic obstructive pulmonary diseaseCRPC-reactive proteinCSFcerebrospinal fluidC-spinecervical spineCTcomputed tom ographyCVPcentral venous pressureCXRchest X-rayD5 1/2NS5%dextrose in 0.45%normal salineDICdissem inated intravascular coagulationDIEAPdeep inferior epigastric artery perforator flapDIPdistal ratioulnarDVTdeep venous thrombosisEBLestimated blood lossECRBextensor carpi radialis brevisEQCLextensor carpi radialis brevisEDCextensor digitorum communisEDCextensor digitorum communisEDCextensor digitorum communisEDCextensor digiti mininiEDMextensor policis brevisEPMextensor policis brevisEPB<		· ·
APBabductor policis brevisAPDafferent pupilary defectAPLabductor policis longusAPTTactivated PTTASAaspirinBPblood pressureBSAbody surface areaBSAbody surface areaBSAbody surface areaCBCcomplete blood countChem-7a basic metabolic panelCKcreatine kinaseCMCcarpom etacarpal ligam entCNcranial nerveCOPDchronic obstructive pulmonary diseaseCRFcerebrospinal fluidC-spinecervical spineCTcomputed tom ographyCVPcentral venous pressureCXRchest X-rayD5 1/2NSS%dextrose in 0.45%normal salineDICdistal interpalangealDIPdistal interpalangealDIPdistal interpalangealDISIdorsal intercalated segment instabilityDDDdegenerative joint diseaseDRUdistal radioulnarDVTdege venous thrombosisEBLestimated blood lossECRBextensor carpi radialis longusECCextensor carpi indialis revisEDGelectromyoramEMGelectromyoramEMAeutertor orginalisEMGelectromyoramEMAeutertor orginalisEPAflexor digiti mininiEPBextensor policis brevisEPAflexor orginaliasFDAflexor digitorum sperficalisF		
APDafferent pupillary defectAPLabductor pollicis longusAPTTactivated PTTASAaspirinBPblood pressureBSAbody surface areaBSABbody surface area burnedCBCcomplete blood countChem-7a basic metabolic panelCKcreatine kinaseCMCcarpometacarpalCMLcarpometacarpalCMLcarpometacarpal ligamentCNcranial nerveCOPDchronic obstructive pulmonary diseaseCRPC-reactive proteinCSFcerebrospinal fluidC-spinecervical spineCTcomputed tomographyCVPcentral venous pressureCXRchest X-rayDICdisseminated intravascular coagulationDIEAPdeep inferior epigastric artery perforator flapDIPdistal interphalangealDINdegenerative joint diseaseDRUdistal radioulnarDVTdeep venous thrombosisEBLestimated blood lossECRLextensor carpi radialis longusECUextensor carpi adialis is provisEBLestimated flictis propriusEDMeeteromyogramEMGelectromyogramEMAeuteric mixture of local anestheticsENAGelectromyogramENAGelectromyogramEMAeuteric mixture of local anestheticsENAGelectromyogramEMAeuteric mixture of local anestheticsE		-
APLabductor pollicis longusAPTTactivated PTTASAaspirinBPblood pressureBSAbody surface areaBSABbody surface area burnedCBCcomplete blood countChem-7a basic metabolic panelCKcreatine kinaseCMCcarpom etacarpalCMLcarpom etacarpalCMLcarpom etacarpalCMPchreaterpalCMPcreative proteinCSFcerebrospinal fluidC-spinecervical spineCTcomputed tomographyCVPcentral venous pressureCXRchest X-rayD51/2NSS%dextrose in 0.45%normal salineDICdisseminated intravascular coagulationDIEAPdeep inferior epigastric artery perforator flapDIPdistal interphalangealDISIdorsal intercalated segment instabilityDDdegenerative joint diseaseDRUdistal radioulnarDVTdeep venous thrombosisEBLextensor carpi radialis longusECQextensor carpi radialis longusECUextensor digiti minimiEDPextensor digiti minimiEDPextensor digiti minimiEDPextensor pollicis propriusEMGelectromyogramEMAeutectic mixture of local anestheticsENGelectromourongraphyENTcar, nose, and throatEPBextensor pollicis longusFRemergency room </td <td></td> <td>-</td>		-
APTTactivated PTTASAaspirinBPblood pressureBSAbody surface areaBSAbody surface area burnedCBCcomplete blood countChem-7a basic metabolic panelCKcreatine kinaseCMLcarpometacarpalCMLcarpometacarpalCMLcarpometacarpalCMLcarpometacarpalCMLcarpometacarpalCMLcarpometacarpalCMLcarpometacarpalCMLcarpometacarpalCMLcarpometacarpalCMLcarpometacarpalCMLcarpometacarpalCMLcarpometacarpalCMLcarpometacarpalCMLcarpometacarpalCMLcarpometacarpalCMLcarpometacarpalCMLcarpometacarpalCSFcerebrospinal fluidC-spinecervical spineCTcomputed tomographyCVPcentral venous pressureCXRchest X-rayDICdisseminated intravascular coagulationDIEAPdeep inferior epigastric artery perforator flapDIPdistal interphalangealDISIdorsal intercalated segment instabilityDDDdegenerative joint diseaseDRUdistal radioulnarDVTdeep venous thrombosisEBLestimated blood lossECRextensor carpi radialis longusEDMextensor digiti minimiEDMextensor digiti minimiEPPe		
ASAaspirinBPblood pressureBSAbody surface areaBSABbody surface area burnedCDCcomplete blood countChem-7a basic metabolic panelCKcreatine kinaseCMCcarpometacarpal ligamentCNLcarpometacarpal ligamentCNcranial nerveCOPDchronic obstructive pulmonary diseaseCRPC-reactive proteinCSFcerebrospinal fluidC-spinecervical spineCTcomputed tomographyCVPcentral venous pressureCXRchest X-rayD5 1/2NS5%dextrose in 0.45%normal salineDICdisseminated intravascular coagulationDIEAPdeep inferior epigastric artery perforator flapDISIdorsal intercalated segment instabilityDJDdegenerative joint diseaseDRUdistal radioulnarDVTdeep venous thrombosisEBLextensor carpi radialis brevisECRBextensor carpi radialis longusECUextensor digit in mimiEPPextensor digit in mimiEPPextensor policis propriusEMGelectroneuronographyENTear energency roomESRery of digit in mimiEPDextensor policis longusERemergency roomESRery of digit in mimiEPDflexor carpi ulnarisFDAflexor carpi ulnarisFDAFood and Drug AdministrationFPBflexor dig		
BPbiod pressureBSAbody surface areaBSABbody surface area burnedCBCcomplete blood countChem-7a basic metabolic panelCKcreatine kinaseCMCcarpometacarpalCMLcarpometacarpal ligamentCNcranial nerveCOPDchronic obstructive pulmonary diseaseCRPC-reactive proteinCSFcerebrospinal fluidC-ranic obstructive pulmonary diseaseCRPcereative proteinCSFcerebrospinal fluidC-ranic obstructive pulmonary diseaseCRPcerative proteinCSFcerebrospinal fluidC-ranic obstructive pulmonary diseaseCRPcerative proteinCSFcerebrospinal fluidC-ranic obstructive pulmonary diseaseCRRchest X-rayDS 1/2NS5%dextrose in 0.45%normal salineDICdissem inated intravascular coagulationDIEAPdeep inferior epigastric artery perforator flapDIPdistal interphalangealDISIdorsal intercalated segment instabilityDJDdegenerative joint diseaseDRUdistal radioulnarDVTdeep venous thrombosisEELestimated blood lossECRBextensor carpi radialis longusEDCextensor digitir minimiEDMextensor digitir minimiEDMelectromugraphyENTear, nose, and throatEPBextensor pollicis longusERcertorearpi r		
BSAbody surface areaBSABbody surface area burnedCBCcomplete blood countChem-77a basic metabolic panelCKcreatine kinaseCMCcarpometacarpalCMLcarpometacarpal ligamentCNcranial nerveCOPDchronic obstructive pulmonary diseaseCRPC-reactive proteinCSFcerebrospinal fluidC-spinecervical spineCTcomputed tomographyCVPcentral venous pressureCXRchest X-rayD5 1/2NS5%dextrose in 0.45%normal salineDICdissem inated intravascular coagulationDIEAPdeep inferior epigastric artery perforator flapDDdistal interphalangealDISIdorsal intercalated segment instabilityDDdegenerative joint diseaseDRUdistal radioulnarDVTdeep venous throm bosisEBLextensor carpi radialis brevisECRLextensor carpi radialis longusECQextensor digitorum communisEDMextensor digitorum communisEDMextensor policis propriusEMGelectromyogramEMIAeutectic mixture of local anestheticsENGelectroneuronographyENTear, nose, and throatEPBextensor policis brevisEPLextensor policis brevisEPLextensor policis brevisEPGflexor carpi radialisFDAFood and Drug AdministrationFDPflexor		
BSABbody surface area burnedCBCcomplete blood countChem-7a basic metabolic panelCKcreatine kinaseCMCcarpometacarpalCMLcarpometacarpal ligamentCNcranial nerveCOPDchronic obstructive pulmonary diseaseCRPC-reactive proteinCSFcerebrospinal fluidC-spinecervical spineCTcomputed tomographyCVPcentral venous pressureCXRchest X-rayD5 1/2NSS%dextrose in 0.45%normal salineDICdisseminated intravascular coagulationDIEAPdeep inferior epigastric artery perforator flapDIPdistal interphalangealDIDdegenerative joint diseaseDRUdistal radioulnarDVTdeep venous thrombosisEBLextensor carpi radialis brevisECRextensor carpi radialis longusECUextensor carpi radialis longusECUextensor digiti minimiEDAelectromyogramEMIAeutectic mixture of local anestheticsENGelectromyogramEMIAeutectic mixture of local anestheticsENG<		
CBCcomplete blood countChem-7a basic metabolic panelCKcreatine kinaseCMCcarpometacarpalCMLcarpometacarpal ligamentCNcranial nerveCOPDchronic obstructive pulmonary diseaseCRPC-reactive proteinCSFcerebrospinal fluidC-spinecervical spineCTcomputed tomographyCVPcentral venous pressureCXRchest X-rayD5 1/2NS5%dextrose in 0.45%normal salineDICdisseminated intravascular coagulationDIPdistal interphalangealDISIdorsal intercalated segment instabilityDJDdegenerative joint diseaseDRUdistal radioulnarDVTdeep venous thrombosisEBLestimated blood lossECRBextensor carpi radialis longusECUextensor carpi radialis longusECUextensor digitorum communisEDMelectroneuronographyEMGelectroneuronographyEMGelectroneuronographyENTear, nose, and throatEPBextensor pollicis brevisEPLextensor pollicis longusERGelectroneuronographyENTflexor carpi radialisEPDflexor carpi radialisEPDflexor carpi radialisECUextensor digitorum communisEDMelectroneuronographyENTear, nose, and throatEPBextensor pollicis longusEPLextensor		-
Chem-7a basic metabolic panelCKcreatine kinaseCMCcarpometacarpalCMLcarpometacarpal ligamentCNcranial nerveCOPDchronic obstructive pulmonary diseaseCRPC-reactive proteinCSFcerebrospinal fluidC-spinecervical spineCTcomputed tomographyCVPcentral venous pressureCXRchest X-rayD5 1/2NS5%dextrose in 0.45%normal salineDICdisseminated intravascular coagulationDIEAPdeep inferior epigastric artery perforator flapDIPdistal interphalangealDIDdegenerative joint diseaseDRUdistal radioulnarDVTdeep venous thrombosisEELextensor carpi radialis brevisECRLextensor carpi radialis longusECUextensor digit minimiEDMextensor digit orum communisEDMelectromyogramEMIAeutectic mixture of local anestheticsENGelectroneuronographyENTear, nose, and throatEPBextensor pollicis longusERemergency roomESRerythrocyte sedimentation rate (or sed rate)FOAFood and Drug AdministrationFDPflexor digiti minimiEPPfrexor digitorum guperficialisFPPfrexor digitorum superficialisFPPfrexor digitorum superficialisFPPfrexor digitorum superficialis		-
CKcreatine kinaseCMCcarpometacarpalCMLcarpometacarpal ligamentCNcranial nerveCOPDchronic obstructive pulmonary diseaseCRPC-reactive proteinCSFcerebrospinal fluidC-spinecervical spineCTcomputed tomographyCVPcentral venous pressureCXRchest X-rayD5 1/2NS5%dextrose in 0.45%normal salineDICdisseminated intravascular coagulationDIEAPdeep inferior epigastric artery perforator flapDIPdistal interphalangealDISIdorsal intercalated segment instabilityDDDdegenerative joint diseaseDRUdistal radioulnarDVTdeep venous thrombosisEBLestimated blood lossECRBextensor carpi radialis longusECUextensor carpi radialis longusEDMextensor digiti minimiEIPextensor digiti minimiEIPextensor propriusEMGelectronwyogramEMIAeutectic mixture of local anestheticsENGelectronographyENTear, nose, and throatEPBextensor pollicis brevisEPAflexor carpi radialisFDAFood and Drug AdministrationFDAFood and Drug AdministrationFDMflexor digitorum profundusFDAFood and Drug AdministrationFDMflexor digitorum superficialisFPPfresh frozen plasmaFPBflexor digit		-
CMCcarpometacarpalCMLcarpometacarpalCMLcarpometacarpalCNcranialCOPDchronic obstructive pulmonaryCOPDchronic obstructive pulmonaryCRPC-reactive proteinCSFcerebrospinalCTcomputedCMRcerticalCVPcentralCXRchest X-rayD51/2NS5%dextrose in 0.45%normalDECdissemDEAPdeepdeepinferiorDICdissemdistalinterphalangealDISIdorsalDRUdistal radioulnarDVTdeep venousDVTdeep venous thrombosisEBLestimated bloodECRBextensor carpi radialis brevisECUextensor carpi radialis longusECUextensor digitorum communisEDMelectromyogramEMGelectroneuronographyEMIAeutectic mixture of local anestheticsENoGelectroneuronographyENTear, nose, and throatEPBextensor policis brevisEPAery of administrationFDAFood and Drug AdministrationFDAflexor digiti minimiFDAFood and Drug AdministrationFDAFood and Drug AdministrationFDAFood and Drug AdministrationFDAflexor digitorum superficialisFPBflexor digitorum superficialisFPBflexor digitorum superficialis <td></td> <td></td>		
CMLcarpometacarpal ligamentCNcranial nerveCOPDchronic obstructive pulmonary diseaseCRPC-reactive proteinCSFcerebrospinal fluidC-spinecervical spineCTcomputed tomographyCVPcentral venous pressureCXRchest X-rayD5 1/2NS5%dextrose in 0.45%normal salineDICdissem inated intravascular coagulationDIEAPdeep inferior epigastric artery perforator flapDDdistal interphalangealDISIdorsal intercalated segment instabilityDDdegenerative joint diseaseDRUdistal radioulnarDVTdeep venous thrombosisEBLestimated blood lossECRBextensor carpi radialis longusECUextensor carpi ulnarisEDCextensor digitorum communisEDMelectromyogramEMGelectroneuronographyENTear, nose, and throatEPBextensor pollicis brevisEPAflexor carpi radialisEPAextensor pollicis longusERentertoreuronographyENTear, nose, and throatEPBextensor pollicis longusERerythrocyte sedimentation rate (or sed rate)PCRflexor digitorum rofundusFDAFood and Drug AdministrationFDMflexor digitorum profundusFDAFood and Drug AdministrationFDMflexor digitorum superficialisFPBflexor digitorum superficialis <td></td> <td></td>		
CNcranial nerveCOPDchronic obstructive pulmonary diseaseCRPC-reactive proteinCSFcervical spineCTcomputed tomographyCVPcentral venous pressureCXRchest X-rayD5 1/2NS5%dextrose in 0.45%normal salineDICdissem inated intravascular coagulationDIEAPdeep inferior epigastric artery perforator flapDIPdistal interphalangealDSIdorsal intercalated segment instabilityDDDdegenerative joint diseaseDRUdistal radioulnarDVTdeep venous thrombosisEELestimated blood lossECRBextensor carpi radialis brevisECQUextensor carpi radialis longusECUextensor digitorum communisEDMetertoneuronographyEMGelectromyogramEMIAeutectic mixture of local anestheticsENoGelectronouronographyENTear, nose, and throatEPBextensor pollicis brevisECRflexor carpi radialisEDMextensor pollicis longusEMGelectronouronographyENTear, nose, and throatEPDflexor carpi radialisEPDflexor carpi radialisEPDflexor carpi radialisEPDflexor carpi radialisEMGelectronouronographyENTear, nose, and throatEPDflexor carpi radialisEPDflexor carpi radialisEPDflexor carpi radialis <td></td> <td></td>		
COPDchronic obstructive pulmonary diseaseCRPC-reactive proteinCSFcerebrospinal fluidC-spinecervical spineCTcomputed tomographyCVPcentral venous pressureCXRchest X-rayD5 1/2NS5%dextrose in 0.45%normal salineDICdissem inated intravascular coagulationDIEAPdeep inferior epigastric artery perforator flapDIPdistal interphalangealDISIdorsal intercalated segment instabilityDJDdegenerative joint diseaseDRUdistal radioulnarDVTdeep venous thrombosisEBLextensor carpi radialis longusECUextensor carpi radialis longusECUextensor digiti minimiEIPextensor digiti minimiEIPextensor digiti minimiEIPextensor pollicis propriusEMGelectromyogramEMIAeutectic mixture of local anestheticsENGGelectroneuronographyEPRertensor pollicis longusFRemergency roomESRertythrocyte sedimentation rate (or sed rate)FCQflexor carpi radialisFDMflexor digiti minimiFDPflexor digiti minimiFDPfle		
CRPC-reactive proteinCSFcerebrospinal fluidC-spinecervical spineCTcomputed tomographyCVPcentral venous pressureCXRchest X-rayD5 1/2NS5%dextrose in 0.45%normal salineDICdissem inated intravascular coagulationDIEAPdeep inferior epigastric artery perforator flapDJNdistal interphalangealDISIdorsal intercalated segment instabilityDJDdegenerative joint diseaseDRUdistal radioulnarDVTdeep venous thrombosisEBLextensor carpi radialis brevisECRLextensor carpi radialis longusECUextensor digitorum communisEDMextensor digitorum communisEDMextensor digitorum communisEDMextensor indicis propriusEMGelectroneuronographyENTear, nose, and throatEPBextensor pollicis longusFRemergency roomESRerythrocyte sedimentation rate (or sed rate)FCAflexor digiti minimiFDAFood and Drug AdministrationFDMflexor digitorum profundusFDPflexor digitorum superficialisFFPfresh frozen plasm aFPBflexor policis brevis		
CSFccrebrospinal fluidC-spinecervical spineCTcomputed tomographyCVPcentral venous pressureCXRchest X-rayD5 1/2NS5%dextrose in 0.45%normal salineDICdissem inated intravascular coagulationDIEAPdeep inferior epigastric artery perforator flapDIPdistal interphalangealDISIdorsal intercalated segment instabilityDDdegenerative joint diseaseDRUdistal radioulnarDVTdeep venous thrombosisEBLestimated blood lossECRBextensor carpi radialis brevisECQUextensor carpi radialis longusECQUextensor carpi radialis longusEDCextensor digitorum communisEDMextensor digit minimiEIPextensor indicis propriusEMGelectromyogramEMIAeutectic mixture of local anestheticsENGGelectroneuronographyENTear, nose, and throatEPBextensor pollicis brevisFPLextensor pollicis longusERemergency roomESRerythrocyte sedimentation rate (or sed rate)FCRflexor digit minimiFDAFood and Drug AdministrationFDMflexor digit orum superficialisFFPfrexor digit orum superficialisFFPflexor digitorum superficialis		
C-spinecervical spineCTcomputed tomographyCVPcentral venous pressureCXRchest X-rayD5 1/2NS5%dextrose in 0.45%normal salineDICdissem inated intravascular coagulationDIEAPdeep inferior epigastric artery perforator flapDIPdistal interphalangealDISIdorsal intercalated segment instabilityDJDdegenerative joint diseaseDRUdistal ratioulnarDVTdeep venous thrombosisEBLestimated blood lossECRBextensor carpi radialis brevisECUextensor digitorum communisEDCextensor digitorum communisEDMextensor digitorum communisEDMelectromyogramEMGelectromyogramEMLAeutectic mixture of local anestheticsENGelectroneuronographyENTear, nose, and throatEPBextensor pollicis brevisEFLextensor pollicis longusERemergency roomESRerythrocyte sedimentation rate (or sed rate)FCQflexor carpi radialisFDAFood and Drug AdministrationFDMflexor digitorum superficialisFFPfresh flozen plasmaFPBflexor digitorum superficialis		-
CTcomputed tomographyCVPcentral venous pressureCXRchest X-rayD5 1/2NS5%dextrose in 0.45%normal salineDICdisseminated intravascular coagulationDIEAPdeep inferior epigastric artery perforator flapDIPdistal interphalangealDISIdorsal intercalated segment instabilityDJDdegenerative joint diseaseDRUdistal radioulnarDVTdeep venous thrombosisEBLestimated blood lossECRBextensor carpi radialis brevisECUextensor carpi indialis longusECUextensor digitorum communisEDMextensor digitorum communisEDMetectromyogramEMGelectromyogramEMGelectroneuronographyENTear, nose, and throatEPBextensor pollicis brevisERemergency roomESRerythrocyte sedimentation rate (or sed rate)FCQflexor carpi radialisFDAFloxor digitorum profundusFDAFlexor digitorum profundusFDAFlexor digitorum profundusFFPfresh frozen plasm aFPBflexor digitorum superficialisFFPflexor pollicis brevis		•
CVPcentral venous pressureCXRchest X-rayD5 1/2NS5%dextrose in 0.45%normal salineDICdissem inated intravascular coagulationDIEAPdeep inferior epigastric artery perforator flapDIPdistal interphalangealDISIdorsal intercalated segment instabilityDJDdegenerative joint diseaseDRUdistal radioulnarDVTdeep venous thrombosisEBLestimated blood lossECRBextensor carpi radialis brevisECUextensor carpi radialis longusEDCextensor digitorum communisEDMextensor digit in inimiEIPextensor digit in servisEMGelectromyogramEMLAeutectic mixture of local anestheticsENGelectroneuronographyENTear, nose, and throatEPBextensor pollicis longusERemergency roomESRerythrocyte sedimentation rate (or sed rate)FCQflexor carpi ulnarisFDAFood and Drug AdministrationFDAFood and Drug AdministrationFDAFood and Drug AdministrationFDAflexor digit orum superficialisFFPfresh frozen plasmaFPBflexor digitorum superficialis	-	_
CXRchest X-rayD5 1/2NS5%dextrose in 0.45%normal salineDICdissem inated intravascular coagulationDIEAPdeep inferior epigastric artery perforator flapDIPdistal interphalangealDISIdorsal intercalated segment instabilityDDdegenerative joint diseaseDRUdistal radioulnarDVTdeep venous thrombosisEBLestimated blood lossECRBextensor carpi radialis brevisECRLextensor carpi radialis longusECUextensor carpi radialis longusEDCextensor digitorum communisEDMextensor digiti minimiEIPextensor indicis propriusEMGelectromyogramEMLAeutectic mixture of local anestheticsENGGelectroneuronographyENTear, nose, and throatEPBextensor pollicis brevisERemergency roomESRerythrocyte sedimentation rate (or sed rate)FCRflexor carpi radialisFDAFood and Drug AdministrationFDAfood and Drug AdministrationFDMflexor digitorum profundusFDSflexor digitorum superficialisFFPfresh frozen plasmaFPBflexor pollicis brevis		
D5 1/2NS5%dextrose in 0.45%normal salineDICdissem inated intravascular coagulationDIEAPdeep inferior epigastric artery perforator flapDIPdistal interphalangealDISIdorsal intercalated segment instabilityDDdegenerative joint diseaseDRUdistal radioulnarDVTdeep venous thrombosisEBLestim ated blood lossECRBextensor carpi radialis brevisECRLextensor carpi radialis longusECUextensor carpi radialis longusEDCextensor digitorum communisEDMextensor digit minimiEIPextensor indicis propriusEMGelectromyogramEMLAeutectic mixture of local anestheticsENGelectroneuronographyENTear, nose, and throatEPBextensor pollicis brevisEPLextensor pollicis longusERengency roomESRerythrocyte sedimentation rate (or sed rate)FCRflexor carpi radialisFDAFood and Drug AdministrationFDMflexor digit in mimiFDPflexor digitorum profundusFDSflexor digitorum superficialisFFPfresh frozen plasmaFPBflexor pollicis brevis		*
DICdissem inated intravascular coagulationDIEAPdeep inferior epigastric artery perforator flapDIPdistal interphalangealDISIdorsal intercalated segment instabilityDIDdegenerative joint diseaseDRUdistal radioulnarDVTdeep venous thrombosisEBLestimated blood lossECRBextensor carpi radialis brevisECRLextensor carpi radialis longusECUextensor carpi ulnarisEDCextensor digitorum communisEDMextensor digit minimiEIPextensor digit i minimiEMGelectromyogramEMLAeutectic mixture of local anestheticsENOGelectroneuronographyENTear, nose, and throatEPBextensor pollicis brevisEPLflexor carpi radialisFOXflexor carpi radialisFOXflexor carpi radialisFDAFood and Drug AdministrationFDAFloxor digit i minimiFDPflexor digitorum profundusFDPflexor digitorum superficialisFFPfresh frozen plasmaFPBflexor pollicis brevis		
DIEAPdeep inferior epigastric artery perforator flapDIPdistal interphalangealDISIdorsal intercalated segment instabilityDJDdegenerative joint diseaseDRUdistal radioulnarDVTdeep venous thrombosisEBLestim ated blood lossECRBextensor carpi radialis brevisECUextensor carpi radialis longusECUextensor digitorum communisEDMextensor digiti minimiEIPextensor indicis propriusEMGelectromyogramEMLAeutectic mixture of local anestheticsENGelectroneuronographyENTear, nose, and throatEPBextensor pollicis longusERemergency roomESRerythrocyte sedimentation rate (or sed rate)FCRflexor carpi radialisFDAFood and Drug AdministrationFDAFood and Drug AdministrationFDPflexor digitorum profundusFDSflexor digitorum profundusFDSflexor digitorum profundusFPBflexor digitorum profundusFPBflexor digitorum profundusFPBflexor digitorum profundus		
DIPdistal interphalangealDISIdorsal intercalated segment instabilityDJDdegenerative joint diseaseDRUdistal radioulnarDVTdeep venous thrombosisEBLestimated blood lossECRBextensor carpi radialis brevisECRLextensor carpi radialis longusECUextensor carpi radialis longusEDCextensor digitorum communisEDMextensor digiti minimiEIPextensor indicis propriusEMGelectromyogramEMLAeutectic mixture of local anestheticsENGelectroneuronographyENTear, nose, and throatEPBextensor pollicis longusERemergency roomESRerythrocyte sedimentation rate (or sed rate)FCRflexor carpi radialisFDAFood and Drug AdministrationFDMflexor digitorum profundusFDPflexor digitorum profundusFDSflexor digitorum superficialisFFPfresh frozen plasmaFPBflexor pollicis brevis		6
DISIdorsal intercalated segment instabilityDJDdegenerative joint diseaseDRUdistal radioulnarDVTdeep venous thrombosisEBLestimated blood lossECRBextensor carpi radialis brevisECRLextensor carpi radialis longusECUextensor carpi ulnarisEDCextensor digitorum communisEDMextensor digiti minimiEIPextensor indicis propriusEMGelectromyogramEMLAeutectic mixture of local anestheticsENOGelectroneuronographyENTear, nose, and throatEPBextensor pollicis brevisERemergency roomESRerythrocyte sedimentation rate (or sed rate)FCUflexor carpi radialisFCUflexor digiti minimiFDAFood and Drug AdministrationFDMflexor digitorum profundusFDSflexor digitorum superficialisFFPfresh frozen plasmaFPBflexor pollicis brevis		
DJDdegenerative joint diseaseDRUdistal radioulnarDVTdeep venous thrombosisEBLestimated blood lossECRBextensor carpi radialis brevisECRLextensor carpi radialis longusECUextensor carpi ulnarisEDCextensor digitorum communisEDMextensor digiti minimiEIPextensor indicis propriusEMGelectromyogramEMLAeutectic mixture of local anestheticsENOGelectroneuronographyENTear, nose, and throatEPBextensor pollicis brevisERemergency roomESRerythrocyte sedimentation rate (or sed rate)FCQflexor carpi radialisFCUflexor carpi radialisFDAFood and Drug AdministrationFDMflexor digitorum profundusFDSflexor digitorum superficialisFFPfresh frozen plasmaFPBflexor pollicis brevis		
DRUdistal radioulnarDVTdeep venous thrombosisEBLestimated blood lossECRBextensor carpi radialis brevisECRLextensor carpi radialis longusECUextensor carpi ulnarisEDCextensor digitorum communisEDMextensor digiti minimiEIPextensor indicis propriusEMGelectromyogramEMLAeutectic mixture of local anestheticsENoGelectroneuronographyENTear, nose, and throatEPBextensor pollicis brevisERemergency roomESRerythrocyte sedimentation rate (or sed rate)FCRflexor carpi ulnarisFDAFood and Drug AdministrationFDMflexor digiti minimiFDPflexor digitorum profundusFDSflexor digitorum superficialisFFPfresh frozen plasmaFPBflexor pollicis brevis		
DVTdeep venous thrombosisEBLestimated blood lossECRBextensor carpi radialis brevisECRLextensor carpi radialis longusECUextensor carpi ulnarisEDCextensor digitorum communisEDMextensor digiti minimiEIPextensor indicis propriusEMGelectromyogramEMLAeutectic mixture of local anestheticsENoGelectroneuronographyENTear, nose, and throatEPBextensor pollicis brevisERemergency roomESRerythrocyte sedimentation rate (or sed rate)FCRflexor carpi radialisFDAFood and Drug AdministrationFDMflexor digiti minimiFDPflexor digitorum profundusFDSflexor digitorum superficialisFFPfresh frozen plasmaFPBflexor pollicis brevis		6 5
EBLestimated blood lossECRBextensor carpi radialis brevisECRLextensor carpi radialis longusECUextensor carpi ulnarisEDCextensor digitorum communisEDMextensor digiti minimiEIPextensor indicis propriusEMGelectromyogramEMLAeutectic mixture of local anestheticsENOGelectroneuronographyENTear, nose, and throatEPBextensor pollicis brevisERemergency roomESRerythrocyte sedimentation rate (or sed rate)FCRflexor carpi radialisFCUflexor carpi ulnarisFDAFood and Drug AdministrationFDMflexor digiti minimiFDPflexor digitorum profundusFDSflexor digitorum superficialisFFPfresh frozen plasmaFPBflexor pollicis brevis		
ECRBextensor carpi radialis brevisECRLextensor carpi radialis longusECUextensor carpi ulnarisEDCextensor digitorum communisEDMextensor digiti minimiEIPextensor indicis propriusEMGelectromyogramEMLAeutectic mixture of local anestheticsENoGelectroneuronographyENTear, nose, and throatEPBextensor pollicis brevisEPLextensor pollicis longusERemergency roomESRerythrocyte sedimentation rate (or sed rate)FCQflexor carpi ulnarisFDAFood and Drug AdministrationFDMflexor digitorum profundusFDSflexor digitorum superficialisFFPfresh frozen plasmaFPBflexor pollicis brevis		
ECRLextensor carpi radialis longusECUextensor carpi ulnarisEDCextensor digitorum communisEDMextensor digiti minimiEIPextensor indicis propriusEMGelectromyogramEMLAeutectic mixture of local anestheticsENoGelectroneuronographyENTear, nose, and throatEPBextensor pollicis brevisEPLextensor pollicis longusERemergency roomESRerythrocyte sedimentation rate (or sed rate)FCRflexor carpi radialisFDAFood and Drug AdministrationFDMflexor digiti minimiFDPflexor digitorum profundusFDSflexor digitorum superficialisFFPfresh frozen plasmaFPBflexor pollicis brevis		
ECUextensor carpi ulnarisEDCextensor digitorum communisEDMextensor digiti minimiEIPextensor indicis propriusEMGelectromyogramEMLAeutectic mixture of local anestheticsENoGelectroneuronographyENTear, nose, and throatEPBextensor pollicis brevisEPLextensor pollicis longusERemergency roomESRerythrocyte sedimentation rate (or sed rate)FCRflexor carpi radialisFDAFood and Drug AdministrationFDMflexor digiti minimiFDPflexor digitorum profundusFDSflexor digitorum superficialisFFPfresh frozen plasmaFPBflexor pollicis brevis		-
EDCextensor digitorum communisEDMextensor digiti minimiEIPextensor indicis propriusEMGelectromyogramEMLAeutectic mixture of local anestheticsENoGelectroneuronographyENTear, nose, and throatEPBextensor pollicis brevisEPLextensor pollicis longusERemergency roomESRerythrocyte sedimentation rate (or sed rate)FCRflexor carpi radialisFCUflexor carpi ulnarisFDAFood and Drug AdministrationFDMflexor digiti minimiFDSflexor digitorum superficialisFFPfresh frozen plasmaFPBflexor pollicis brevis		
EDMextensor digiti minimiEIPextensor indicis propriusEMGelectromyogramEMLAeutectic mixture of local anestheticsENoGelectroneuronographyENTear, nose, and throatEPBextensor pollicis brevisEPLextensor pollicis longusERemergency roomESRerythrocyte sedimentation rate (or sed rate)FCRflexor carpi radialisFCUflexor carpi ulnarisFDAFood and Drug AdministrationFDMflexor digitorum profundusFDSflexor digitorum superficialisFFPfresh frozen plasmaFPBflexor pollicis brevis		-
EIPextensor indicis propriusEMGelectromyogramEMLAeutectic mixture of local anestheticsENoGelectroneuronographyENTear, nose, and throatEPBextensor pollicis brevisEPLextensor pollicis longusERemergency roomESRerythrocyte sedimentation rate (or sed rate)FCRflexor carpi radialisFCUflexor carpi ulnarisFDAFood and Drug AdministrationFDMflexor digiti minimiFDPflexor digitorum profundusFDSflexor digitorum superficialisFFPfresh frozen plasmaFPBflexor pollicis brevis		-
EMGelectromyogramEMLAeutectic mixture of local anestheticsENoGelectroneuronographyENTear, nose, and throatEPBextensor pollicis brevisEPLextensor pollicis longusERemergency roomESRerythrocyte sedimentation rate (or sed rate)FCRflexor carpi radialisFCUflexor carpi ulnarisFDAFood and Drug AdministrationFDMflexor digitorum profundusFDSflexor digitorum superficialisFFPfresh frozen plasmaFPBflexor pollicis brevis		
EMLAeutectic mixture of local anestheticsENoGelectroneuronographyENTear, nose, and throatEPBextensor pollicis brevisEPLextensor pollicis longusERemergency roomESRerythrocyte sedimentation rate (or sed rate)FCRflexor carpi radialisFCUflexor carpi ulnarisFDAFood and Drug AdministrationFDMflexor digiti minimiFDPflexor digitorum profundusFDSflexor digitorum superficialisFFPfresh frozen plasmaFPBflexor pollicis brevis		* *
ENoGelectroneuronographyENTear, nose, and throatEPBextensor pollicis brevisEPLextensor pollicis longusERemergency roomESRerythrocyte sedimentation rate (or sed rate)FCRflexor carpi radialisFCUflexor carpi ulnarisFDAFood and Drug AdministrationFDMflexor digiti minimiFDPflexor digitorum profundusFDSflexor digitorum superficialisFFPfresh frozen plasmaFPBflexor pollicis brevis		
ENTear, nose, and throatEPBextensor pollicis brevisEPLextensor pollicis longusERemergency roomESRerythrocyte sedimentation rate (or sed rate)FCRflexor carpi radialisFCUflexor carpi ulnarisFDAFood and Drug AdministrationFDMflexor digiti minimiFDSflexor digitorum profundusFDSflexor digitorum superficialisFFPfresh frozen plasmaFPBflexor pollicis brevis		
EPBextensor pollicis brevisEPLextensor pollicis longusERemergency roomESRerythrocyte sedimentation rate (or sed rate)FCRflexor carpi radialisFCUflexor carpi ulnarisFDAFood and Drug AdministrationFDMflexor digiti minim iFDPflexor digitorum profundusFDSflexor digitorum superficialisFFPfresh frozen plasmaFPBflexor pollicis brevis		• • •
EPLextensor pollicis longusERemergency roomESRerythrocyte sedimentation rate (or sed rate)FCRflexor carpi radialisFCUflexor carpi ulnarisFDAFood and Drug AdministrationFDMflexor digiti minimiFDPflexor digitorum profundusFDSflexor digitorum superficialisFFPfresh frozen plasmaFPBflexor pollicis brevis		
ERemergency roomESRerythrocyte sedimentation rate (or sed rate)FCRflexor carpi radialisFCUflexor carpi ulnarisFDAFood and Drug AdministrationFDMflexor digiti minimiFDPflexor digitorum profundusFDSflexor digitorum superficialisFFPfresh frozen plasmaFPBflexor pollicis brevis		
ESRerythrocyte sedimentation rate (or sed rate)FCRflexor carpi radialisFCUflexor carpi ulnarisFDAFood and Drug AdministrationFDMflexor digiti minimiFDPflexor digitorum profundusFDSflexor digitorum superficialisFFPfresh frozen plasmaFPBflexor pollicis brevis		
FCRflexor carpi radialisFCUflexor carpi ulnarisFDAFood and Drug AdministrationFDMflexor digiti minimiFDPflexor digitorum profundusFDSflexor digitorum superficialisFFPfresh frozen plasmaFPBflexor pollicis brevis		
FCUflexor carpi ulnarisFDAFood and Drug AdministrationFDMflexor digiti minimiFDPflexor digitorum profundusFDSflexor digitorum superficialisFFPfresh frozen plasmaFPBflexor pollicis brevis		
FDAFood and Drug AdministrationFDMflexor digiti minimiFDPflexor digitorum profundusFDSflexor digitorum superficialisFFPfresh frozen plasmaFPBflexor pollicis brevis		1
FDMflexor digiti minimiFDPflexor digitorum profundusFDSflexor digitorum superficialisFFPfresh frozen plasmaFPBflexor pollicis brevis		_
FDPflexor digitorum profundusFDSflexor digitorum superficialisFFPfresh frozen plasmaFPBflexor pollicis brevis		-
FDSflexor digitorum superficialisFFPfresh frozen plasmaFPBflexor pollicis brevis		-
FFPfresh frozen plasmaFPBflexor pollicis brevis		
FPB flexor pollicis brevis		
		1
rrL Hexor pollicis longus		_
	ΓĽ	nexor pomers longus

