John S. Oghalai Colin L.W. Driscoll

Atlas of Neurotologic and Lateral Skull Base Surgery



Atlas of Neurotologic and Lateral Skull Base Surgery

John S. Oghalai • Colin L.W. Driscoll

Atlas of Neurotologic and Lateral Skull Base Surgery



John S. Oghalai, MD Department of Otolaryngology – Head and Neck Surgery Stanford University Stanford, CA USA Colin L.W. Driscoll, MD Department of Otorhinolaryngology Mayo Medical School Rochester, MN USA

ISBN 978-3-662-46693-3 ISBN 978-3-662-46694-0 (eBook) DOI 10.1007/978-3-662-46694-0

Library of Congress Control Number: 2015946111

Springer Heidelberg New York Dordrecht London © Springer-Verlag Berlin Heidelberg 2016

Illustrations by Scott A. Weldon, MA, CMI, Houston, TX, USA

This work is subject to copyright. All rights are reserved by the Publisher, whether the whole or part of the material is concerned, specifically the rights of translation, reprinting, reuse of illustrations, recitation, broadcasting, reproduction on microfilms or in any other physical way, and transmission or information storage and retrieval, electronic adaptation, computer software, or by similar or dissimilar methodology now known or hereafter developed.

The use of general descriptive names, registered names, trademarks, service marks, etc. in this publication does not imply, even in the absence of a specific statement, that such names are exempt from the relevant protective laws and regulations and therefore free for general use.

The publisher, the authors and the editors are safe to assume that the advice and information in this book are believed to be true and accurate at the date of publication. Neither the publisher nor the authors or the editors give a warranty, express or implied, with respect to the material contained herein or for any errors or omissions that may have been made.

Printed on acid-free paper

Springer-Verlag GmbH Berlin Heidelberg is part of Springer Science+Business Media (www.springer.com)

To my wife, Tracy, and my children, Kevin and Tom, for their support.

To my trainees for their inspiration. To my patients for their faith. John S. Oghalai, MD

To my patients for their trust.

To my family, Sheri, Abigail and Avery for their support. Colin L.W. Driscoll, MD

Acknowledgements

No one learns surgery in a vacuum. Most of the techniques we describe within this text are based upon techniques we learned during training. Since both of us were clinical fellows at the University of California, San Francisco, we certainly must acknowledge our fellowship director and mentor, Robert Jackler, MD. His training, leadership, and enthusiasm for scholarship helped build the foundation for our careers in academic medicine. Dr. Jackler's textbooks, lectures, and writings are wonderful models of educational materials. We hope this text will serve to honor and enhance his legacy.

Additional acknowledgments must go out to the other neurotologists that also trained us. This list is extensive, but includes Bobby Alford, MD, Herman Jenkins, MD, Newton Coker, MD, Anil Lalwani, MD, Steve Cheung, MD, and Steve Harner, MD. Of course, we have also learned from the neurosurgeons we have worked with, including Larry Pitts, MD, Mike McDermott, MD, Mitch Berger, MD, Dan Yoshor, MD, Youssef Comair, MD, David Baskin, MD, Gordon Li, MD, Larry Shuer, MD, Robert Dodd, MD, Gary Steinberg, MD, PhD, Mike Ebersold, MD, and Mike Link, MD.

Of course, we are indebted to Scott Weldon. His skill as a medical illustrator is of the highest level. Besides his incredible talent as an artist, Scott is an easy-going person and a great collaborator. We feel lucky to have been able to work with him on this large project.

Finally, we must express gratitude to the multitude of faculty, fellows, residents, medical students, and visitors that we have had the opportunity to work with, train, and learn from over the years. We find it is this spirit of collegiality, teamwork, learning, and optimism, all while striving to care for our patients with empathy, that makes us feel lucky to have careers as academic skull base surgeons.

John S. Oghalai, MD Colin L.W. Driscoll, MD

Contents

1	Introduction	1
2	General Principles . Room Layout	3 3 4 8 9 10 14
3	Middle Fossa ApproachesApproach to the Internal Auditory Canal.Kawase's Triangle ApproachOrbitocraniozygomatic Approach	19 19 33 37
4	Posterior Fossa Approaches Translabyrinthine Approach Transcochlear Approach Retrosigmoid Approach Far Lateral Approach	51 51 72 83 104
5	Combined Approach to the Middle and Posterior Fossa	115
6	Infratemporal Fossa ApproachesPostauricular Approach to the Infratemporal FossaPreauricular Approach to the Infratemporal FossaPre- and Postauricular Approach to the Infratemporal Fossa	131 131 162 181
7	Temporal Bone Surgery for Infectious DiseaseSimple Mastoidectomy for Acute MastoiditisRetrolabyrinthine Craniotomy for IntracranialComplications of Acute MastoiditisSubtotal (Circumferential) Petrosectomy for Acute Petrositisor Skull Base Osteomyelitis	193 193 196 214
8	Temporal Bone Surgery for Encephaloceles, Superior Semicircular Canal Dehiscence, Neoplasia, and Lesions of the Petrous Apex Repair of Temporal Lobe Encephalocele Repair of Superior Semicircular Canal Dehiscence. Temporal Bone Resection Drainage of Petrous Apex Lesions.	221 221 235 238 254
9	Facial Nerve Surgery	263
10	Cochlear Implantation	281

11	Surgery for Vertigo	303	
	Endolymphatic Shunt	303	
	Vestibular Nerve Section	307	
	Labyrinthectomy	308	
12	Complications and Additional Thoughts	311	
Ind	Index		

Introduction

Neurotology and skull base surgery is a wonderful career path. We highly recommend it! Patients range in age from the very young to the elderly and range in health from being completely normal to having multiple severe comorbidities. The pathologies are variable, spanning the spectrum from uncomplicated benign lesions to highly complex life-threatening lesions. Operating in and around the skull base is complex because of the detailed anatomy, large vascular structures, and the presence of cranial nerves. As you become an expert in this anatomy, you will be able to resect formidable-appearing tumors with superb survival rates and limited morbidity. Most patients will return to active and productive lives.

The importance of having a dedicated skull base surgical team cannot be overstated. There is a synergistic effect when the group works as a coordinated team in the management of these complex tumors and pathologies. A dedicated neurotologist, neurosurgeon, neuroradiologist, radiation oncologist, intraoperative monitoring technician, proficient surgical scrub, and experienced ICU staff are all critical to success. A high case volume is required to generate the necessary expertise.

The increasing use of stereotactic radiotherapy and observation strategies to treat vestibular schwannoma has led to a decline in surgical volume. However, these strategies have added options that increase patient choice and have improved outcomes for many patients. Since benign skull base tumors often have minimal presenting symptoms, surgical treatment and associated cranial neuropathies may make a patient feel worse after treatment than before treatment. Involving the patient in the selection of treatment planning, in our opinion, makes them much more satisfied when living with side effects after the chosen treatment strategy. Thus, you should embrace the consideration of these and any other future treatment strategies and always discuss these options. This atlas contains both illustrations and case examples. The illustrations show the anatomy and the key steps in the surgical approaches. The case examples highlight unique features relevant to the approach. For example, pre- and postoperative radiographic images are included to demonstrate representative pathologies and the expected results. Similarly, intraoperative photos demonstrate specific features of the procedure that are often quite subtle but, when followed, can help to achieve ideal results. Most importantly, we have found that the careful review of case examples is an excellent way to teach residents and fellows the process of surgical decision-making. When you have a challenging case, we hope that by scanning the cases in this book, you will be able to find a similar case that can help guide your treatment planning.

Each chapter in this atlas covers approaches to different regions of the skull base. However, the head and neck are not easily divided up as many structures involve multiple regions. Also, many tumors involve more than one region. Thus, many of the approaches overlap. For example, a temporal bone tumor invading into the parotid gland and posterior fossa may be best treated with a transcochlear approach (Chap. 4) combined with a temporal bone resection (Chap. 8). Do not feel limited by the nomenclature of each approach, which is based upon CPT coding. Instead, treat each patient as an individual by considering the physical exam and radiographic imaging findings when deciding what structures need to be removed and what can be preserved. This thought process will help you to figure out which approach or combination of approaches will best allow you to perform the procedure you wish to perform. Many tumors call for creativity, an exciting aspect of the specialty.

General Principles

Room Layout

 Room layout for an approach on the right side. The bed should be turned 180° from the anesthesiologist to allow maximum room around the patient's head. Having the microscope base at the head of the bed allows the assistant to sit under the boom arm and observe through the side arm. The scrub nurse sits across the patient from the surgeon to facilitate the handing of instruments. He/she can have a Mayo stand near the patient's head to hold the commonly used instruments, cottonoid patties, Surgicel, and Gelfoam. All of the rest of the less frequently used instruments can be kept on the back table. The neurophysiologist can realistically be placed anywhere in the room. However, he/she should be close enough so that the surgeon can communicate with the neurophysiologist and be able to hear the speaker from their machine.

Your anesthesia colleagues may initially not be enthusiastic about being away from the head of the bed but will adapt. The sooner after induction of anesthesia that the table can be turned, the sooner the case can be started. An experienced team should be ready to make an incision 45 min after the patient enters the OR. Once the OR table is turned, multiple people can work simultaneously to place an arterial line, Foley catheter, or EMG monitoring electrodes and to work on patient positioning.

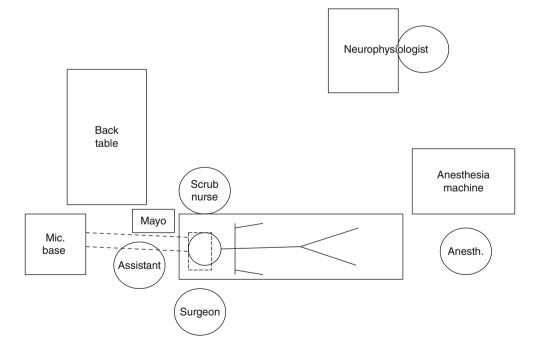

Use of the Mayfield Head Holder

2. A Mayfield head holder serves two important purposes. First, it rigidly fixates the head so it will not move relative to the operating table. Second, it allows for the attachment of adjustable retractors. We typically use the Greenberg retractor system or the Budde Halo system. By rigidly connecting the table, the head, and the retractor, there is less opportunity for unexpected movements to occur during the surgery. While not every skull base surgery needs the use of the Mayfield, it is often helpful in long cases or those where careful brain retraction is expected.

The Mayfield has three pins. To securely clamp the head, the two pins are typically placed near the back of the head and must be seated above the nuchal line (the horizontal ridge of bone in the back of the head where the posterior paraspinal muscles attach). Ideally, pinning is performed so that one of these two pins is placed under the head to reduce the risk of gravity pulling the patient's head out of the pins during the long surgery. After first making sure the two pins are firmly in contact with the head, the side with the single pin is then clamped down near the front of the head. Before pinning the patient, bacitracin ointment is applied to the three pins. Also, the anesthesiologist should be warned. The stimulation associated with pinning can often require additional sedation.



3. Pinning must be performed carefully so as not to traumatize the patient's neck or brachial plexus with overstretching. In this example, the patient was pinned for a retrosigmoid approach for vestibular schwannoma resection. Note the large café au lait spot consistent with this patient's diagnosis of neurofibromatosis type II. A shoulder bump was placed to help rotate the torso slightly.

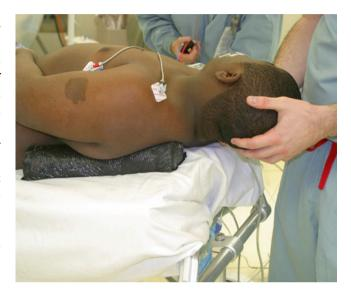

- 4. The posterior two pins are seated first to ensure that they both make firm contact with the skull above the nuchal line. During this process, the person applying the pins must be sure not to accidentally poke the hand of the person holding the patient's head. Note the glob of bacitracin ointment on the anterior pin.
- 5. Next, the single pin is brought in. With lateral skull base surgery, this pin often needs to be placed in the forehead. While this is not ideal because of the postoperative pigmentation that can occur in that spot, it is not worth the risk of trying to move the pin to a hair-bearing area. It will not hold the head tightly, and the head may slide out of the pins during the long surgery.

