Jian-min Yao Jing-hong Xu *Editors*

Atlas of Cleft Lip and Palate & Facial Deformity Surgery





Atlas of Cleft Lip and Palate & Facial Deformity Surgery

Jian-min Yao • Jing-hong Xu Editors

Atlas of Cleft Lip and Palate & Facial Deformity Surgery





Editors Jian-min Yao Hangzhou Plastic Surgery Hospital Hangzhou China

Jing-hong Xu Department of Plastic Surgery Zhejiang University Hangzhou China

The First Affiliated Hospital Zhejiang University School of Medicine Hangzhou China

Jointly published with Shanghai Scientific and Technical Publishers, Shanghai, China ISBN 978-981-15-4418-7 ISBN 978-981-15-4419-4 (eBook) https://doi.org/10.1007/978-981-15-4419-4

© Shanghai Scientific and Technical Publishers 2020

This work is subject to copyright. All rights are reserved by the Publishers, whether the whole or part of the material is concerned, specifically the rights of translation, reprinting, reuse of illustrations, recitation, broadcasting, reproduction on microfilms or in any other physical way, and transmission or information storage and retrieval, electronic adaptation, computer software, or by similar or dissimilar methodology now known or hereafter developed. The use of general descriptive names, registered names, trademarks, service marks, etc. in this publication does not imply, even in the absence of a specific statement, that such names are exempt from the relevant protective laws and regulations and therefore free for general use.

The publishers, the authors, and the editors are safe to assume that the advice and information in this book are believed to be true and accurate at the date of publication. Neither the publishers nor the authors or the editors give a warranty, express or implied, with respect to the material contained herein or for any errors or omissions that may have been made. The publishers remain neutral with regard to jurisdictional claims in published maps and institutional affiliations.

This Springer imprint is published by the registered company Springer Nature Singapore Pte Ltd. The registered company address is: 152 Beach Road, #21-01/04 Gateway East, Singapore 189721, Singapore

Foreword

Cleft lip and palate and facial deformity surgery has been recorded for thousands of years. Numerous books and articles had been published for cleft lip and palate and facial deformity. Cleft lip and palate and facial deformity surgeries are the basic clinical skills of plastic surgeons. Plastic surgeon is "the craftsman of the human body" to some extent. To be a good plastic surgeon, we should learn more, practice more, and summarize more. So, I recommend the book *Atlas of Cleft Lip and Palate & Facial Deformity Surgery* to all plastic surgeons. It introduces the details of surgical procedures, key points, and outcomes of cleft lip and palate and facial deformity with graphs. This book will be undoubtedly of value to plastic surgeons.

The highest level of ethics is like water, so is medical ethics. A good doctor must be a noble person. Medical is a lifelong journey. The book *Atlas of Cleft Lip and Palate & Facial Deformity Surgery* written by Dr. Yao is based on his 30 years' experience of "Operation Smile China." Working with Dr. Han Kai, the founder of "Operation Smile China," Dr. Yao treated more than 30 thousand children with cleft lip and palate for free. He brought them a new life with smiles. I think *Atlas of Cleft Lip and Palate & Facial Deformity Surgery* is a textbook of plastic surgery, as well as a textbook of medical ethics. So, I recommend this book to you and write this as the foreword.

Shanghai, China July 31, 2018 Wang Wei

Editorial Board of Atlas of Cleft Lip and Palate & Facial Deformity Surgery

Editor, Jian-min Yao, Hangzhou Plastic Surgery Hospital **Editor**, Jing-hong Xu, Department of Plastic Surgery, Zhejiang University The First Affiliated Hospital, Zhejiang University School of Medicine

Chief Umpire, Wei Wang, Shanghai Ninth People Hospital, Shanghai Jiaotong University School of Medicine **Adviser**, Kai Han, Hangzhou Operation Smile Charity Hospital

Compilers (Surnames Arranged in Number of Strokes)

Jin-ping Ding, Beijing Hospital Sheng Ding, Hangzhou Plastic Surgery Hospital Liang Ma, Hangzhou Plastic Surgery Hospital Lei Zhu, Hangzhou Plastic Surgery Hospital Sheng Chen, Hangzhou Plastic Surgery Hospital Feng-jing Zhao, Hangzhou Plastic Surgery Hospital Wen-feng Zhang, Hangzhou Plastic Surgery Hospital Jian-min Yao, Hangzhou Plastic Surgery Hospital Yun-ping Huang, Hangzhou Plastic Surgery Hospital Wei-hua Wu, Hangzhou Plastic Surgery Hospital Cheng Liu, Jiangxi Provincial People's Hospital Bao Zhu, Zhejiang Provincial people's Hospital Hui Xu, Xinjiang Uygur Autonomous Region People's Hospital Chang-long Zhou, Ningbo Medical Treatment Center Lihuili Hospital Yong-hong Zhu, The Third Affiliated Hospital of Nanchang University Wen-yan Wu, Chengdu Bada Medical Aesthetics Hospital Rui-yu Qin, Xiaoshan Hospital Wen-yang Wang, Hangzhou Operation Smile Charity Hospital Wei-jun Fan, Hangzhou Operation Smile Charity Hospital Kai Han, Hangzhou Operation Smile Charity Hospital Li-min Tang, Hangzhou Operation Smile Charity Hospital Jing-hong Xu, The First Affiliated Hospital, , Zhejiang University School of Medicine Yi-jia Yu, The First Affiliated Hospital, Zhejiang University School of Medicine Chiao-yun Chiu, The First Affiliated Hospital, Zhejiang University School of Medicine Ze-ren Shen, The First Affiliated Hospital, Zhejiang University School of Medicine Ming-yuan Xu, The First Affiliated Hospital, Zhejiang University School of Medicine Wei-qiang Tan, Sir Run Run Shaw Hospital, Zhejiang University School of Medicine Zheng-cai Wang, Sir Run Run Shaw Hospital, Zhejiang University School of Medicine Tao Zhang, Sir Run Run Shaw Hospital, Zhejiang University School of Medicine Xiao-feng Wang, Sir Run Run Shaw Hospital, Zhejiang University School of Medicine

Preface

Congenital cleft lip and palate is a kind of facial deformity with a high incidence. The criterion for evaluating the effect of repair lies in the aesthetic appearance and functional recovery after repair, and the former is particularly important. Without good appearance, good functions are hard to achieve for cleft lip and palate patients. Because of the different manifestations of the deformity and the different degrees of the defect in cleft lip and palate patients, the surgical methods are various. Each method has its own advantages and disadvantages. As professor Wang Wei said: "there is no best way of any operation, only the most suitable indications." To make best use of the advantages and bypass the disadvantages, and in line with the principle of minimally invasive, efficient, and simple surgery, the author compiled the book Atlas of Cleft Lip and Palate & Facial Deformity Surgery with his colleagues. Based on the experience of various clinical operations in this field over the past 30 years, this book consists of the basic theories and comprehensive skills of surgery, plastic surgery, and maxillofacial surgery and integrates the knowledge and wisdom of dozens of experts in China. This monograph illustrates the surgical methods and procedures one by one in order to make them intuitive and easy to understand. In order to enrich the content, besides the surgical methods of cleft lip and palate, the book also introduces the repair methods of other facial deformities, which also contains the wisdom of the author and many experts and scholars. We hope that the book is self-explanatory and understandable to readers.

The book contains more than 1900 colorful surgical photographs, which are mainly from the "Operation Smile China" project of Lip and Palate Surgery and the accumulation of decades of clinical practice. This book is divided into two sections with five chapters and briefly introduces various surgical methods of cleft lip and palate, including recommended methods, alternative methods, procedures, and steps of repair surgeries by the way of pictures and graphics. It also emphasizes on describing common and practical surgical methods for cleft lip and palate and also explores innovative surgical skills and operative techniques.

The purpose of the book is to provide a high-quality bibliography for colleagues in plastic surgery, oral and maxillofacial surgery, cosmetic surgery, and otolaryngology to improve the ability of repairing cleft lip and palate and other facial deformities.

Due to the limitation of time, experience, and academic level, there are inevitably shortcomings and mistakes in this book. We urge our readers to criticize and correct them while referring to them.

Hangzhou, China July 18, 2018 Jian-min Yao Jing-hong Xu

Introduction

Atlas of Cleft Lip and Palate & Facial Deformity Surgery is a book which systematically introduces the classification, surgical methods, and outcomes of cleft lip and palate and facial deformities with diagrams. "Operation Smile China" offers more than 1900 photographs to this book, as well as our 30 years of clinical experience.

This book is divided into two parts. Part I contains the classification, special suture techniques, surgical procedures, and case series of cleft lip and palate. Part II mainly contains the reparation of congenital facial deformities and facial defects.

This book is suitable for junior plastic surgeons, oral surgeons, cosmetic surgeons, and otolaryngologists. We wish this book will be of benefit to improving clinical skills of reparation of cleft lip and palate and facial deformities.

Contents

Par	t I Classification and Operation of Cleft Lip and Palate
1	Classification of Cleft Lip and Palate
2	Repair Methods for Cleft Lip and Palate17Liang Ma, Li-min Tang, and Jian-min Yao
3	Surgical Instruments of Cleft Lip and Palate.51Wen-yang Wang, Yun-ping Huang, and Jian-min Yao
4	Special Suture Technique
Par	t II Repair of Cleft Lip
5	Repair of Unilateral Cleft Lip75Cheng Liu and Jian-min Yao
6	Repair of Bilateral Cleft Lip
7	Repair of Median Cleft Lip147Wen-yan Wu and Jian-min Yao
8	Repair of Secondary Cleft Lip Deformity
Part III Repair of Cleft Palate	
9	Repair of Unilateral Cleft Palate
10	Repair of Bilateral Cleft Palate
11	Repair of Alveolar Cleft
12	Pharyngoplasty (Posterior Pharyngeal Flaps)
13	Repair of Postpalateplasty Complications257Chiao-yun Chiu and Jian-min Yao

Part IV Repair of Other Congenital Facial Deformities

14	Repair of Congenital Eye Deformity269Ze-ren Shen, Rui-yu Qing, and Jian-min Yao
15	Repair of Congenital Nasal Deformity
16	Repair of Congenital Oral Lip Deformity
17	Repair of Congenital Ear Deformity.289Bao Zhu, Sheng Ding, and Jian-min Yao
18	Repair of Congenital Torticollis Deformity
Part V Repair of Acquired Facial Deformity	
19	Repair of Eye Defect
19 20	Repair of Eye Defect
	Repair of Eye Defect
20	Repair of Eye Defect

About the Editor



Jian-min Yao is Chief surgeon, the first leader of key medical specialties in Hangzhou, a member of the fifth and sixth session of Plastic Surgery Branch of Zhejiang Medical Association, a member of the second session of Medical Cosmetology and Aesthetics Branch of Zhejiang Medical Association, the vice chairman in the first session of Society of Plastic Surgery and Microsurgery of Hangzhou Medical Association, a member of experts for medical malpractice appraisal of Hangzhou Medical Association, a member of the standing committee in the first session of Hand Surgery Branch of Zhejiang Medical Association, the vice chairman in the first session of limb function reconstruction specialized committee of Zhejiang Rehabilitation Medical Association, a member of special editorial board in the seventh and eighth session of *Chinese* Journal of Microsurgery, a member of communication editorial board in the ninth session of Chinese Journal of Microsurgery, and the vice chairman in the first session of Microsurgery Branch of Zhejiang Medical Association.

He has published more than 50 academic papers, including 14 SCI papers and 23 papers in Chinese core journals, and obtained a national utility model patent. Besides, he has undertaken and completed 11 provincial and municipal research projects, which achieved advanced levels domestically and abroad, respectively. In 1995, he won the third prize of Zhejiang Science and Technology Progress Award. In 1997, he won the third prize of scientific and technological achievements of the Ministry of Health and the first prize of Hangzhou Science and Technology Progress Award. He is the chief editor of Atlas of Clinical Surgery for Hand-foot Wound Flap Repair and Congenital Deformities of Hand and Upper Limb in Chinese and English versions. And he was the deputy editor of many academic monographs, Errors and Complications Management in Plastic Surgery for example. In 1997, he studied at Beckman Laser Institute & Medical Clinic in the University of California. And in 2007, he visited for communication at Luisenhospital Aachen in Germany. In 1997, he was listed as the third-level training candidate of the trans-century scientific and technological talents in Hangzhou.



Jing-hong Xu is medical doctor of plastic surgery, chief surgeon, and doctoral supervisor of Zhejiang University. He is a student of *Wang Wei*, who is a famous plastic and cosmetic professor in China. And he is in charge of the plastic surgery degree program in the Medical College of Zhejiang University and the director of plastic surgery in the First Affiliated Hospital of Medical College of Zhejiang University as well. Besides, he is a member of plastic and aesthetic surgeon branch of Chinese Medical Doctor Association, the vice chairman of plastic surgery branch of Zhejiang Medical Association, a member of experts for medical malpractice appraisal of Zhejiang Medical Association, and a member of microsurgery branch of Zhejiang Medical Association.

Being engaged in aesthetic plastic surgery career for 27 years and participated in more than 20,000 plastic and cosmetic operations, he has obtained a national invention patent and directed three national research projects and three provincial research projects. Also, he has published 36 SCI papers and guided 32 doctoral students and postgraduates so far.

Part I

Classification and Operation of Cleft Lip and Palate

Classification of Cleft Lip and Palate

Yi-jia Yu and Jian-min Yao

1.1 Classification of Cleft Lip

Cleft lip can be classified into three groups according to the fissure site: unilateral cleft lip, bilateral cleft lip, and median cleft lip [1].

1.1.1 Unilateral Cleft Lip

Unilateral cleft lip can be classified into three levels: minimal cleft lip, unilateral incomplete cleft lip, and unilateral complete cleft lip.

1.1.1.1 Minimal Cleft Lip (First-Degree Cleft Lip)

The split is limited in red lip, with or without orbicularis oris disruption (Fig. 1.1).

1.1.1.2 Unilateral Incomplete Cleft Lip (Second-Degree Cleft Lip)

The upper lip is partially split, and the nasal base is intact. It can be divided into unilateral shallow second-degree cleft lip (the cleft is less than half of the lip height, Fig. 1.2) and unilateral deep second-degree cleft lip (the cleft is more than half of the lip height, Fig. 1.3).

1.1.1.3 Unilateral Complete Cleft Lip (Third-Degree Cleft Lip)

The split is completely from the upper lip to the nasal base (Fig. 1.4).

1.1.2 Bilateral Cleft Lip

Bilateral cleft lip is classified into three groups according to whether the anterior jaw is protruding.

1.1.2.1 Type One Bilateral Cleft Lip

The anterior jaw is not protruding. Both sides are first-degree cleft lip or second-degree cleft lip (Fig. 1.5).

1.1.2.2 Type Two Bilateral Cleft Lip

The anterior jaw of one side is protruding, with third-degree cleft lip. The other side is first-degree cleft lip or second-degree cleft lip (Fig. 1.6).

1.1.2.3 Type Three Bilateral Cleft Lip

Bilateral anterior jaw protruding, with third-degree cleft lip (Fig. 1.7).

Y.-j. Yu

The First Affiliated Hospital, Zhejiang University School of Medicine, Hangzhou, China

J.-m. Yao (⊠) Hangzhou Plastic Surgery Hospital, Hangzhou, China

© Shanghai Scientific and Technical Publishers 2020 J.-m. Yao, J.-h. Xu (eds.), *Atlas of Cleft Lip and Palate & Facial Deformity Surgery*, https://doi.org/10.1007/978-981-15-4419-4_1



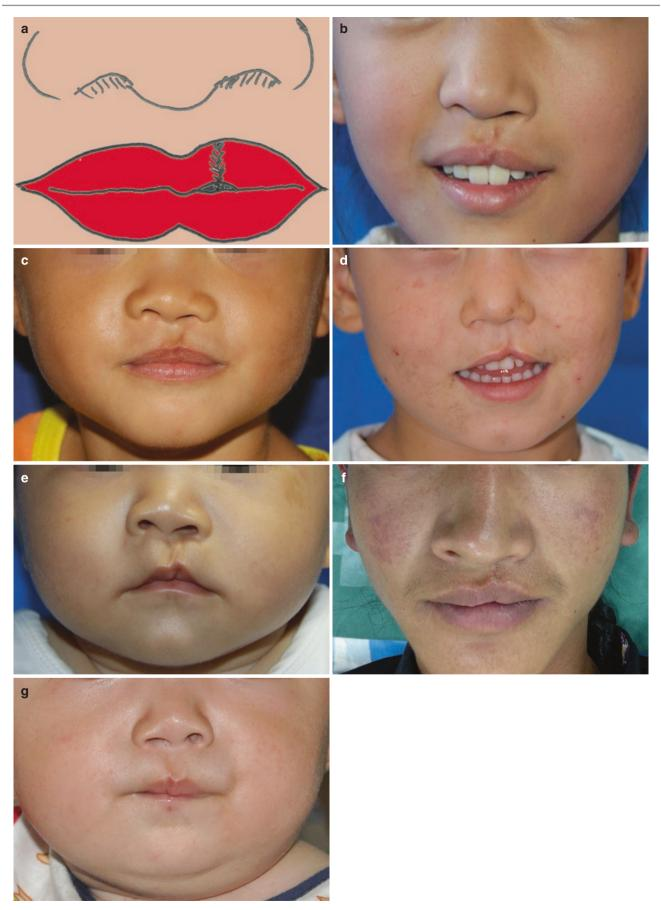

Fig. 1.1 Minimal cleft lip (first-degree cleft lip). (a) split of red lip; (b) (c) split of red lip with orbicularis oris disruption; D–G crack and gap of red lip