# TEACHING A'TLAS of BRAIN IMAGING

Nancy J. Fischbein William P. Dillon A. James Barkovich

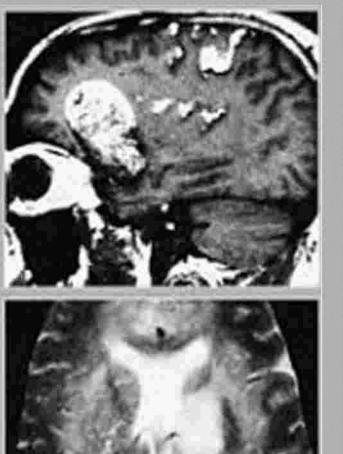

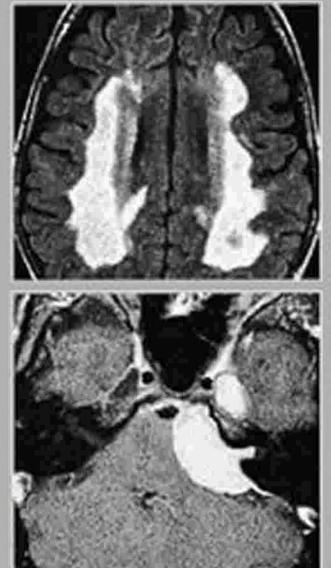



# **Teaching Atlas** of Brain Imaging

# **Teaching Atlas** of Brain Imaging

#### Nancy J. Fischbein, M.D.

Assistant Professor of Radiology Department of Radiology University of California, San Francisco San Francisco, California

#### William P. Dillon, M.D.

Professor of Radiology, Neurology, and Neurosurgery Department of Radiology University of California, San Francisco San Francisco, California

#### A. James Barkovich, M.D.

Professor of Radiology, Neurology, Pediatrics, and Neurosurgery Department of Radiology University of California, San Francisco San Francisco, California

2000



Thieme New York • Stuttgart Thieme New York 333 Seventh Avenue New York, NY 10001

Teaching Atlas of Brain Imaging Nancy J. Fischbein, M.D. William P. Dillon, M.D. A James Barkovich, M.D.

Executive Editor: Jane Pennington, Ph.D., Editorial Director: Avé McCracken Developmental Editor: Caroi A, Bader Developmental Manager: Kathleen P. Lyons Director, Production and Manufacturing: Anne Vinnicombe Senior Production Editor: Eric L. Gladstone Marketing Director: Phyllis Gold Sales Manager: Ross Lumpkin Chief Financial Officer: Seth S. Fishman President: Brian D. Scanlan Cover Designer: Kevín Kall Compositor: Alexander Graphics Printer: Maple-Vail

Library of Congress Cataloging-in-Publication Data

Teaching atlas of brain imaging / editors. Nancy Fischbein, Wilham P. Dillon, James Barkovich. p сm. Includes bibliographical references and index. ISBN 0-86577-862-0. — ISBN 3-13-116341-0 1. Brain-Tomography-Atlases, 2. Brain-Magnetic resonance intaging-Atlases. 3. Brain-Tomography-Case studies. 4. Brain-Magnetic resonance imaging-Case studies. I. Fischbein, Nancy. II, Dillon, William P., 1952-. III. Barkovich, A. James, 1952-[DNLM: I. Brain Diseases-radiography atlases. 2. Brain Diseasesradiography case studies.] RC386.6 T64T43 1999 616.8'04754-dc21 DNLM/DLC for Library of Congress

98-32391 CIP

Copyright© 2000 by Thieme Medical Publishers, Inc. This book, including all parts thereof, is legally protected by copyright. Any use, exploitation, or commercialization outside the narrow limits set by copyright legislation, without the publisher's consent, is illegal and liable to prosecution. This applies in particular to photostat reproduction, copying, mimeographing or duplication of any kind, translating, preparation of microfilins, and electronic data processing and storage.

Important note: Medical knowledge is ever-changing. As new research and clinical experience broaden our knowledge, changes in treatment and drug therapy may be required. The authors and editors of the material herein have consulted sources believed to be reliable in their efforts to provide information that is complete and in accord with the standards accepted at the time of publication. However, in view of the possibility of human error by the authors, editors, or publisher of the work herein, or changes in medical knowledge, neither the authors, editors, publisher, nor any other party who has heen involved in the preparation of this work, warrants that the information contained herein is in every respect accurate or complete, and they are not responsible for any errors or omissions or for the results obtained from use of such information. Readers are encouraged to confirm the information contained herein with other sources. For example, readers are advised to check the product information sheet included in the package of each drug they plan to administer to be certain that the information. This recommendation is of particular importance in connection with new or infrequently used drugs.

Some of the product names, patents, and registered designs referred to m this book are m fact registered tradentarks or proprietary names even though specific reference to this fact is not always made in the text. Therefore, the appearance of a name without designation as proprietary is not to be construed as a representation by the publisher that It is in the public domain.

Printed in the United States of America 5 4 3 2

TNY ISBN 0-86577-862-0 GTV ISBN 3-13-116341-0 We dedicate this book to T. Hans Newton, M.D. In addition to his numerous other contributions to the field of neuroradiology, Dr. Newton initiated UCSF Neuroradiology Grand Rounds at which many of these cases were presented.

### CONTENTS

refac	e		2
ckno	wledgments	S	
comm	only Used	Abbreviations	Х
I.	NEOPLA	SM	
	A. Supr	ratentorial	
	Case 1.	Grade II Astrocytoma	
	Case 2.	Gliosarcoma	
	Case 3.	Oligodendroglioma	
	Case 4.	Ganglioglioma	
	Case 5.	Gliomatosis Cerebri	
	Case 6.	Metastatic Disease	
	Case 7.	Ependymoma	
	Case 8.	Dysembryoplastic Neuroepithelial Tumor	
	Case 9.	Lymphoma (non-AIDS-related)	
	Case 10.	Lymphoma (AIDS-related)	
	Case 11.	Primitive Neuroectodermal Tumor	
	Case 12.	Hamartoma of the Tuber Cinereum	
	Case 13.	Pineoblastoma	
	Case 14.	Germ Cell Neoplasm of Pineal Region	
	Case 15.	Pituitary Microadenoma	
	Case 16.	Pituitary Macroadenoma	
	Case 17.	Rathke's Cleft Cyst	
	Case 18.	Craniopharyngioma	
	Case 19.	Germ Cell Neoplasm	
	Case 20.	Neurocytoma	
	Case 21.	Meningioma	
	Case 22.	Subependymoma	
	Case 23.	Choroid Plexus Papilloma	
	Case 24.	Arachnoid Cyst	
	Case 25.	Dermoid Cyst	
	Case 26.	Colloid Cyst	

#### **B.** Infratentorial

Case 27.	Juvenile Pilocytic Astrocytoma	91
Case 28.	Hemangioblastoma	95
Case 29.	Tectal Glioma	98
Case 30.	Pontine Glioma	101
Case 31.	Medulloblastoma	104
Case 32.	Ependymoma	108
Case 33.	Acoustic Neuroma	111
Case 34.	Meningioma	115
Case 35.	Epidermoid	118
Case 36.	Glioblastoma Multiforme of Cerebellopontine Angle	121
Case 37.	Lipoma	124

#### II. INFECTION

Case 38.	Congenital Cytomegalovirus	129
Case 39.	Congenital Toxoplasmosis	132
Case 40.	Herpes Simplex Virus Type 2	135
Case 41.	Neonatal Meningitis with Infarct	139
Case 42.	H. flu Meningitis with Subdural Effusion	143
Case 43.	Pediatric AIDS	146
Case 44.	Acute Cerebellitis	149
Case 45.	Brain Abscess	153
Case 46.	Herpes Simplex Virus Type 1	157
Case 47.	Neurocysticercosis	161
Case 48.	Tuberculosis	165
Case 49.	Lyme Disease	169
Case 50.	CNS Aspergillosis	172
Case 51.	HIV Encephalitis	176
Case 52.	Progressive Multifocal Leukoencephalopathy	179
Case 53.	CNS Toxoplasmosis	183
Case 54.	Cryptococcosis	187
Case 55.	Cytomegalovirus Ventriculitis	191
Case 56.	Meningovascular Syphilis	194
Case 57.	Subdural Empyema	198

#### III. DURAL/LEPTOMENINGEAL PROCESSES

Case 58.	Meningioma	205
Case 59.	Dural Metastases (Pachymeningitis Hemorrhagica)	209
Case 60.	Sarcoid	213
Case 61.	Spontaneous Intracranial Hypotension	216
Case 62.	Meningeal Carcinomatosis	220
Case 63.	Bacterial Meningitis	223
Case 64.	Coccidioides Meningitis	227
Case 65.	Superficial Siderosis	230

#### IV. VASCULAR/ISCHEMIC

Case 66.	Berry Aneurysm	235
Case 67.	Giant Aneurysm	239
Case 68.	Benign Perimesencephalic Hemorrhage	243
Case 69.	Middle Cerebral Artery Infarction	247
Case 70.	Watershed Injury	252
Case 71.	Basilar Artery Thrombosis	256
Case 72.	Arterial Dissection	260
Case 73.	Hypotensive Bleed	264
Case 74.	Global Anoxic Injury	268
Case 75.	Cavernous Malformation	272
Case 76.	Arteriovenous Malformation	277
Case 77.	Venous Angioma	282
Case 78.	Carotid Cavernous Fistula	286
Case 79.	Dural Arteriovenous Fistula	290
Case 80.	Primary Angiitis of CNS	294
Case 81.	Fibromuscular Dysplasia	298
Case 82.	Takayasu Arteritis	302
Case 83.	Periventricular Leukomalacia	306
Case 84.	Neonatal Hypoxic-Ischemic Encephalopathy	310

#### CONTENTS

	Case 85.	Moyamoya Disease	315
	Case 86.	Vein of Galen Malformation	320
	Case 87.	Sickle Cell Disease	325
	Case 88.	Dural Sinus Thrombosis/Venous Infarction	329
V.	WHITE I	MATTER DISEASE/METABOLIC	
	Case 89.	Multiple Sclerosis	335
	Case 90.	Acute Disseminated Encephalomyelitis	339
	Case 91.	Central Pontine/Extrapontine Myelinolysis	343
	Case 92.	Post-Seizure Changes	347
	Case 93.	Carbon Monoxide Poisoning	351
	Case 94.	Adrenoleukodystrophy	354
	Case 95.	Leigh Disease	358
	Case 96.	Krabbe's Disease	362
	Case 97.	Pelizaeus-Merzbacher Disease	366
	Case 98.	Organic Acidopathy	370
VI.	NON-INF	FECTIOUS INFLAMMATORY/IDIOPATHIC	
	Case 99.	Systemic Lupus Erythematosus	377
	Case 100.	Langerhans' Cell Histiocytosis	381
		Wernicke's Encephalopathy	386
	Case 102.	Mesial Temporal Sclerosis	390
VII.	NEUROD	DEGENERATIVE/BASAL GANGLIA DISORDERS	
	Case 103.	Amyotrophic Lateral Sclerosis	397
		Creutzfeldt-Jakob Disease	401
		Hallervorden-Spatz Disease	404
	Case 106.	Wilson's Disease	408
	Case 107.	Huntington's Disease	412
	Case 108.	Olivopontocerebellar Atrophy	416
	Case 109.	Primary Cerebral Amyloid Angiopathy	419
VIII.	TRAUMA		
	Case 110.	Epidural Hematoma	425
		Subdural Hematoma	428
		Diffuse Axonal Injury	431
		Parenchymal Contusion	435
	Case 114.	Non-Accidental Trauma	438
IX.	РНАКОМ	IATOSES	
	Case 115.	Neurofibromatosis Type 1	445
		Neurofibromatosis Type 2	449
		Tuberous Sclerosis	453
		von Hippel-Lindau Disease	457
		Sturge-Weber Syndrome	461
	Case 120.	Neurocutaneous Melanosis	465
X.		IITAL MALFORMATIONS/SYNDROMES	
	-	atentorial	
		Agenesis of the Corpus Callosum	471
		Holoprosencephaly	474
	Case 123.	Septo-optic Dysplasia	478

Case 124.	Hydranencephaly	 481
Case 125.	Cephalocele	 484

#### **B.** Infratentorial

Case	126.	Chiari I	489
Case	127.	Chiari II	492
Case	128.	Dandy-Walker Spectrum	495
Case	129.	Lhermitte-Duclos	499

#### XI. MALFORMATIONS OF CORTICAL DEVELOPMENT

Case 130.	Hemimegalencephaly	505
Case 131.	Subependymal Nodular Heterotopia	508
Case 132.	Band Heterotopia	512
Case 133.	Lissencephaly	515
Case 134.	Polymicrogyria	518
Case 135.	Schizencephaly	522
Case 136.	Focal Cortical Dysplasia	525

#### XII. CRANIAL NERVES

Cranial Nerve I		
Case 137. Olfactory Neuroblastoma	532	
Case 138. Neurosarcoidosis	535	
Cranial Nerve II	538	
Case 139. Optic Neuritis	540	
Case 140. Chiasmal Glioma	542	
Case 141. Occipital Lobe Infarction	544	
Cranial Nerve III	547	
Case 142. Aneurysm of Posterior Communicating Artery	549	
Case 143. Radiation Injury	552	
Case 144. Brainstem Infarction	554	
Cranial Nerve IV	556	
Case 145. Pseudotumor of the Cavernous Sinus	557	
Case 146. Traumatic CN IV Palsy	559	
Cranial Nerve V		
Case 147. Acute Disseminated Encephalomyelitis	563	
Case 148. Herpetic Neuritis	565	
Case 149. Schwannoma of CN V	568	
Case 150. Squamous Cell Carcinoma	571	
Cranial Nerve VI	574	
Case 151. Brainstem Abscess and Meningitis	576	
Case 152. Duane's Syndrome	579	
Cranial Nerve VII	581	
Case 153. Bell's Palsy	583	
Case 154. Hemifacial Spasm	585	
Case 155. Hemangioma of the Facial Canal	587	
Case 156. Perineural Spread of Tumor Along CN VII	589	
Cranial Nerve VIII		
Case 157. Vestibular Schwannoma	593	
Case 158. Intralabyrinthine Vestibular Schwannoma	595	

#### CONTENTS

	Cranial Ne	erve IX	597
	Case 159.	Aneurysm of the Posterior Inferior Cerebellar Artery	598
	Case 160.	Meningioma of the Jugular Foramen	600
	Case 161.	Schwannoma of CN IX	602
	Cranial Ne	erve X	605
	Case 162.	Lateral Medullary Infarction	607
	Case 163.	Glomus Jugulare Tumor	610
	Cranial Ne	erve XI	613
	Case 164.	Iatrogenic Injury to CN XI	614
	Case 165.	Schwannoma of CN XI	616
	Cranial Ne	erve XII	618
	Case 166.	Nasopharyngeal Adenoid Cystic Carcinoma	620
	Case 167.	Skull Base Osteomyelitis	623
Index			627

The publisher plans to post additional cases on its web site. Please check the following URL: http://www.thieme.com/display/663.

### PREFACE

For many years, the UCSF Neuroradiology Section has presented the "Unknown Case Conference" on Thursday afternoons. Fellows and residents present unknown cases for members of the audience to discuss and to generate a differential diagnosis and a specific diagnosis.

Over time we have accumulated an extensive teaching file based on these and many other interesting cases that covers a broad spectrum of disease entities that affect the brain, its coverings and the cranial nerves. Broad categories include neoplasm, infection, dural and leptomeningeal processes, white matter disease, trauma, congenital malformations, and phakomatoses, among others. Some cases are relatively straightforward; others are a bit more challenging.

We feel this book will provide a useful review to the senior resident studying for radiology boards as well as to the neuroradiology fellow or practitioner preparing for the CAQ exam. We also hope that practicing general radiologists and neuroradiologists will enjoy testing themselves on these cases and benefiting from the "Pearls and Pitfalls" section included for each case. This book can be read coverto-cover by those desiring a case-based review of numerous brain pathologies that can be diagnosed with CT and MR. Alternatively, the book can be used in "review-mode" by those who desire to test themselves in neuroradiology by looking at the images for each case and comparing their differential diagnosis and diagnosis with ours.

Each case is supported by a brief discussion of etiology, pathology, imaging findings, treatment and prognosis, all in concise bulleted format for easy reference. Discussions are based on up-to-date reviews of current literature, and a few suggested readings are listed for each case. In many cases, additional images ("margin cases") are provided to illustrate entities one might consider in the differential diagnosis or to illustrate additional manifestations of a given disease entity.

It should be noted that the Cranial Nerves section has a slightly different format from that of the other sections in the book. Each nerve is introduced with a review of its function and anatomy. Certain pathologies that affect the intracranial and skull base segments of each cranial nerve are then illustrated and discussed briefly. Extracranial pathologies are covered in another volume (*Teaching Atlas of Head and Neck Imaging*), to be published soon by Thieme.

In developing this book we realized that there were many more cases with excellent teaching points than we could possibly include in this atlas. To avoid creating a huge and expensive tome, we decided to make some additional cases available on the Thieme web site. This site can of course be accessed free of charge, and more information about this can be found in the table of contents.

We have tried to keep our comments to the point and hope that our readers will benefit from what we consider to be the major teaching points concerning a broad spectrum of disorders of brain parenchyma, meninges, and cranial nerves in both adults and children.

> Nancy J. Fischbein, M.D. William P. Dillon, M.D. A. James Barkovich, M.D.

# ACKNOWLEDGMENTS

We gratefully acknowledge the contribution of Paul Cazier, M.D., one of our excellent neuroradiology fellows (1996–1998), to the Congenital Malformations: Infratentorial and Phakomatoses sections, as well as the many UCSF Neuroradiology Fellows, past and present, for their ongoing contributions to the UCSF neuroradiology teaching file.

## COMMONLY USED ABBREVIATIONS

#### **MR/CT Terminology**

CECT	contrast-enhanced CT scan
FLAIR	fluid-attenuated inversion recovery
FSE	fast spin-echo
MPGR	multiplanar gradient-echo
NECT	non-enhanced CT scan
PD-WI	proton density-weighted image
SPGR	spoiled gradient-recalled acquisition in the steady state
T1-W1	T1-weighted image
T2-W1	T2-weighted image

#### **Anatomic Terminology**

ACA	anterior cerebral artery
acomm	anterior communicating artery
AICA	anterior inferior cerebellar artery
CPA	cerebellopontine angle
ECA	external carotid artery
IAC	internal auditory canal
ICA	internal carotid artery
MCA	middle cerebral artery
PCA	posterior cerebral artery
pcomm	posterior communicating artery
PICA	posterior inferior cerebellar artery
SCA	superior cerebellar artery
ther A bhraviations	

#### **Other Abbreviations**

ADEM	acute disseminated encephalomyelitis
AIDS	acquired immunodeficiency syndrome
AVM	arteriovenous malformation

- CMV cytomegalovirus
- GBM glioblastoma multiforme
- HIV human immunodeficiency virus
- HSV herpes simplex virus
- MS multiple sclerosis
- PML progressive multifocal leukoencephalopathy
- TB tuberculosis

### Section I

### Neoplasm

A. Supratentorial

### Case 1

#### **Clinical Presentation**

A 25-year-old man presents with a generalized tonic-clonic seizure. He reports having had an increasing number of headaches over the past 6 months.



