Kidney and Urinary Tract Diseases in the Newborn

Aftab S. Chishti Shumyle Alam Stefan G. Kiessling *Editors*



Kidney and Urinary Tract Diseases in the Newborn

Aftab S. Chishti • Shumyle Alam Stefan G. Kiessling Editors

Kidney and Urinary Tract Diseases in the Newborn



Editors Aftab S. Chishti Division of Pediatric Nephrology Hypertension and Renal Transplantation Kentucky Children's Hospital University of Kentucky Lexington, KY USA

Shumyle Alam Urogenital Center Division of Pediatric Urology Cincinnati Children's Medical Center Cincinnati, OH USA Stefan G. Kiessling Division of Pediatric Nephrology Hypertension and Renal Transplantation Kentucky Children's Hospital University of Kentucky Lexington, KY USA

ISBN 978-3-642-39987-9 ISBN 978-3-642-39988-6 (eBook) DOI 10.1007/978-3-642-39988-6 Springer Heidelberg New York Dordrecht London

Library of Congress Control Number: 2013956542

© Springer-Verlag Berlin Heidelberg 2014

This work is subject to copyright. All rights are reserved by the Publisher, whether the whole or part of the material is concerned, specifically the rights of translation, reprinting, reuse of illustrations, recitation, broadcasting, reproduction on microfilms or in any other physical way, and transmission or information storage and retrieval, electronic adaptation, computer software, or by similar or dissimilar methodology now known or hereafter developed. Exempted from this legal reservation are brief excerpts in connection with reviews or scholarly analysis or material supplied specifically for the purpose of being entered and executed on a computer system, for exclusive use by the purchaser of the work. Duplication of this publication or parts thereof is permitted only under the provisions of the Copyright Law of the Publisher's location, in its current version, and permission for use must always be obtained from Springer. Permissions for use may be obtained through RightsLink at the Copyright Clearance Center. Violations are liable to prosecution under the respective Copyright Law.

The use of general descriptive names, registered names, trademarks, service marks, etc. in this publication does not imply, even in the absence of a specific statement, that such names are exempt from the relevant protective laws and regulations and therefore free for general use.

While the advice and information in this book are believed to be true and accurate at the date of publication, neither the authors nor the editors nor the publisher can accept any legal responsibility for any errors or omissions that may be made. The publisher makes no warranty, express or implied, with respect to the material contained herein.

Printed on acid-free paper

Springer is part of Springer Science+Business Media (www.springer.com)

Preface

Physicians have always been fascinated by the complexity and intricacy of fetal organogenesis including the development of the genitourinary tract. The individual developmental stages, though complicated and still incompletely understood, usually occur without interruptions. On the other hand, newborns can face a wide variety of anomalies of the urinary tract including structural and mechanistic, spanning from acute and reversible to chronic and progressive pathology.

Advances in our understanding of pathophysiologic concepts of disease and the use of new diagnostic modalities have led to increased and early detection of a variety of conditions. In addition, increased experience and new therapeutic interventions are commonly associated with improved outcome in this particularly vulnerable patient population. This has caused a shift in certain areas to now increased interest in neonatal conditions and their possible impact on adult disease.

Care of newborns and infants with congenital kidney and urinary tract disease is complex and requires the expertise of multiple specialists, including nephrologists, urologists, neonatologists as well as other pediatric specialists depending on the condition.

This inaugural edition of "Kidney and Urinary Tract Diseases in Neonates and Infants", a first of its kind as it solely focuses on neonates and infants, attempts to provide a comprehensive overview of common medical and surgical entities that are seen in newborns and tries to be a "hands-on" resource for clinicians working with this particular patient population.

Though a first edition can never be perfect, we think to have included a variety of chapters covering the vast majority of clinical entities providers will encounter in their clinical work.

All chapters are written by experts in the field and the editors are extremely grateful for the time and effort that each contributor has provided to make this endeavor possible and, hopefully, successful.

Any task as complex as the completion of a book publication requires sets of helpful hands in the background. The editors therefore especially appreciate the constant support and guidance of Ms. Joni Fraser as without her help the publication would not have been possible.

Lexington, KY, USA Cincinnati, OH, USA Lexington, KY, USA Aftab S. Chishti Shumyle Alam Stefan G. Kiessling

Contents

1	Development of the Kidney and Lower Urinary Tract Joana Rosa Pereira dos Santos and Tino D. Piscione	1
2	Development of Renal Function in the Fetus and Newborn Lyndsay A. Harshman and Patrick D. Brophy	59
3	Fluid and Electrolyte Physiology in the Fetus and Neonate Isa F. Ashoor, Nilka de Jesús-González, and Michael J.G. Somers	77
4	Electrolyte Disorders in the Newborn	99
5	Assessment of Renal Function	117
6	Nutrition in the Newborn with Renal Disease Sonal Bhatnagar and Steven J. Wassner	127
7	Fetal Urology Amy Hou and Duncan Wilcox	141
8	Urological Imaging in the Newborn Steven J. Kraus and Sara M. O'Hara	151
9	Neonatal Urinary Tract Infection Vimal Chadha and Uri S. Alon	183
10	Posterior Urethral Valves	199
11	Neonatal Obstructive Uropathy Brian A. VanderBrink	211
12	Structural Anomalies of the Bladder and External Genitalia Lauren N. Hendrix and Ali M. Ziada	221

13	Urinary Tract Malignancies of Infancy and Young Childhood John D'Orazio, Samantha Michaels, John Romond, and Joseph Pulliam	239
14	Cystic Renal Disease	263
15	Congenital Nephrotic Syndrome Latawanya D. Pleasant and Stefan G. Kiessling	275
16	Acute Kidney Injury in the Newborn	287
17	Hemodialysis and Continuous Renal Replacement Therapy Megan M. Lo and Timothy E. Bunchman	307
18	Peritoneal Dialysis in the Newborn Joshua J. Zaritsky and Bradley A. Warady	321
19	Transplant Considerations in the Newborn	341
20	Neonatal Hypertension René G. VanDeVoorde and Mark M. Mitsnefes	349
Ind	ex	363

Development of the Kidney and Lower Urinary Tract

Joana Rosa Pereira dos Santos and Tino D. Piscione

1.1 Introduction

Congenital abnormalities of the kidney and urinary tract (CAKUT) are the cause of 30-50 % of end-stage renal disease in young children [307]. CAKUT are represented by a heterogeneous group of renal, ureter, and bladder malformations across a wide range of clinical severity (Table 1.1). The incidence of renal and urinary tract anomalies in humans is 0.3-1.6 per 1,000 live born and stillborn infants [359]. Renal malformations account for 20-30 % of all solidorgan birth defects detected by antenatal sonography during pregnancy [273]. Thirty percent of cases occur in association with extrarenal malformations [359] and may be found as part of over 100 congenital syndromes (Table 1.2) [173].

This chapter approaches CAKUT from an embryological perspective with emphasis on morphologic, cellular, and molecular events in normal urinary tract development. The science of human embryology relates to form and process of tissue development and integrates molecular,

555 University Ave, Toronto, ON,

Canada M5G 1X8

e-mail: joana.dossantos@sickkids.ca

cellular, and structural factors within a dynamic spatiotemporal framework. A clear understanding of human embryology provides a foundation for understanding structure-function relationships within a given tissue or organ. It also renders insight into the pathological basis of congenital malformation resulting from perturbations in normal organ development and leads to the recognition of associated malformations within the same organ system (e.g., genitourinary system) when developmental mechanisms are shared between tissues (e.g., kidney and ureter). Consequently, the principles of urinary tract embryology described in this chapter are fundamental to the diagnosis and clinical management of CAKUT in fetuses and newborns and crucial to understanding the long-term impact of CAKUT on overall health.

Developmental events in kidney, ureter, and bladder morphogenesis are highly conserved across vertebrate species [75]. The use of model organisms such as mice, zebrafish, and frogs has been invaluable for defining gene expression patterns in the embryonic urinary tract system and for providing a spatiotemporal framework upon which to study gene function. Understanding relationships between gene expression and function has been greatly facilitated by the creation of a molecular atlas of gene expression for the developing urinary tract, which can be accessed online through the GenitoUrinary Development Molecular Anatomy Project (GUDMAP; http:// www.gudmap.org/index.html) [117]. Gene function has been largely elucidated through the anal-

J.R.P. dos Santos, MD (🖂)

T.D. Piscione, MD, PhD, FRCP©

Division of Nephrology,

Department of Pediatrics,

The Hospital for Sick Children,

manormations
Renal malformations
Renal agenesis
Renal hypoplasia
Renal dysplasia
Renal duplication
Horseshoe kidney
Renal ectopia (e.g., pelvic kidney)
Cross-fused ectopia
Cystic kidney diseases
Polycystic kidney disease (autosomal dominant, autosomal recessive)
Multicystic dysplastic kidney
Medullary cystic kidney
Nephronophthisis
Ureteral malformations
Ureteral agenesis
Ureteral duplication
Ureteropelvic junction obstruction
Ureteral stricture (distal to the ureteropelvic junction)
Hydroureter (nonobstructive)
Ectopic ureter
Ureterocele
Bladder malformations
Bladder exstrophy
Bladder diverticulum
Vesicoureteral reflux

ysis of embryonic mouse mutant phenotypes generated either by targeted mutagenesis, which disrupts gene function universally, or by conditional mutagenesis, which renders in loss of gene function in a cell-specific or time-dependent manner [159]. This chapter will make reference to genetic studies in mice to gain insight into morphogenetic, molecular, and cellular mechanisms which underlie normal development of the human kidney, ureter, and bladder. By convention, text references to human genes will be noted in capitalized italics whereas mouse genes are in

This chapter is subdivided into broad categories representing stereotypic processes in urinary tract formation. These include descriptions of the

sentence case italics [262].

 Table 1.1 Examples of renal, ureter, and bladder malformations

 Table 1.2
 Human congenital malformation syndromes associated with CAKUT

Syndromes with cystic dysplasia

Syndromes with cystic dyspla	isia	
Apert	Meckel-Gruber	
Bardet-Biedl	Meckel syndrome, type 7	
Branchio-oto-renal	Melnick-Needles	
Campomelic dysplasia	Pallister-Hall	
Cornelia de Lange	Patau (trisomy 13)	
Down (trisomy 21)	Senior-Loken	
Edwards (trisomy 18)	Tuberous sclerosis	
Jeune asphyxiating thoracic	von Hippel-Lindau	
dystrophy	7.11	
	Zellweger	
Syndromes with polycystic ki		
Congenital rubella	Peutz-Jeghers	
Ehlers-Danlos	Pyloric stenosis	
Kaufman-McKusick	Roberts	
Noonan	Short rib-polydactyly, types II, III, and IV	
	Zellweger	
Syndromes with horseshoe ki	•	
Abruzzo-Erickson	Pallister-Hall	
Bowen-Conradi	Pyloric Stenosis	
Cerebro-oculo-facio- skeletal (Pena-Shokeir)	Roberts	
Facio-cardio-renal (Eastman-Bixler)	Trisomy 18 (Edwards)	
Focal Dermal Hypoplasia (Goltz-Gorlin)	Trisomy 21 (Down)	
Oral-cranial-digital	Turner	
(Juberg-Hayward)		
Syndromes with unilateral re	nal agenesis	
Acro-renal-mandibular	Ivemark	
Adrenogenital (21-OH-ase deficiency)	Klippel-Feil	
Alagille	Lacrimo-auriculo-dento- digital	
Cardiofacial	Larsen	
Cat-Eye	Lenz microphthalmia	
Cerebro-oculo-facio-	Mayer-Rokitansky	
skeletal (Pena-Shokeir)		
Chondroectodermal	Miller-Dieker,	
dysplasia (Ellis-van Creveld)	lissencephaly	
Coffin-Siris	Oculo-auriculo-vertebral	
	dysplasia (Goldenhar)	
Congenital rubella	Olfactogenital dysplasia (Russell-Silver)	
Fetal alcohol	Spondylocostal	

Syndromes with renal and/or ureteral duplications				
Congenital Rubella				
Denys-Drash				
aethre-Chotzen)				
renal (Dieker-Opitz) Fetal Alcohol ogenital (21-OH-ase Klippel-Feil				
Klippel-Feil				
li Noonan				
Oculo-auriculo-vertebral dysplasia (Goldenhar)				
-Bayer Rubinstein-Taybi				
Trisomy 21				
Turner				
Syndromes with hydroureter or hydronephrosis				
Johanson-Blizzard				
Kaufman-McKusick				
Larsen				
Manlaa				
Menkes				
Noonan Bularia atanasia				
Pyloric stenosis				
Spondylocostal dysostosis				
Wolfram				
1				
Marfan				
Mayer-Rokitansky				
Oculo-auriculo-vertebral				
Craniosynostosis-radial Oculo-auriculo-vertebra plasia (Baller-Gerold) dysplasia (Goldenhar)				
Pallister-Hall				
Seckel				
Spondylocostal				
dysostosis				
asia				
Ivemark				
Poland				
a de Lange Pyloric Stenosis				
Seckel				
Townes-Brock				
rophy				

Table 1.2 (continued)

Reproduced with modifications from Clarren [63], with permission

early embryonic origins of the kidneys, ureters, and bladder, as well as descriptions of later events involved in renal collecting duct and nephron morphogenesis, ureter formation, and bladder development. Within each subdivision, attention is given to genetic or molecular control mechanisms essential for executing key developmental programs. Specific references to urinary tract morphogenesis in embryonic mice are made when orthologous events in humans have not been fully characterized. Consequently, the information in this chapter serves as a framework for understanding the breadth and complexity of anatomical and functional defects of the urinary system that present clinically in the fetus and newborn infant.

1.2 Embryonic Origins of the Urinary System

1.2.1 Overview of the Early Urinary Tract Embryology

The mammalian urinary system has embryologic cellular origins in the mesodermal and endodermal germ layers of the post-gastrulation embryo [76]. Mesodermal derivatives comprise all epithelial cell types of the mature nephron, renal pelvis, and ureter, as well as non-epithelial cell types including glomerular endothelial and mesangial cells, renal parenchymal interstitial cells (also known as stromal cells), ureteral and bladder smooth muscle cells, and adipocytes and connective tissue-producing fibrocytes of the renal capsule and ureter and bladder adventitia. Endodermal tissue, on the other hand, gives rise to the luminal epithelial cells of the bladder and urethra. Kidney and ureter development requires the initial formation of a mesoderm-derived embryonic structure known as the nephric duct (also known as the Wolffian duct or mesonephric duct). Conversely, bladder development is preceded by formation of the urogenital sinus. The following sections (Sects. 1.2.2 and 1.2.3) describe formation of the nephric duct and urogenital sinus, respectively. Table 1.3 compares the chronology of human and mouse urinary tract development.

	Human	Mouse
Pronephros		
First appearance	22 days	9 days
Regresses by	25 days	10 days
Mesonephros		
First appearance	24 days	10 days
Regresses by	16 weeks	14 days
Metanephros appears	28–32 days	11 days
Collecting tubules and nephrons	44 days	13 days
Glomeruli	8–9 weeks	14 days
Nephrogenesis ceases	34–36 weeks	4–7 days after birth
Length of gestation	40 weeks	19 days

Table 1.3 Embryonic time table for nephrogenesis:human versus mouse

Reproduced with modifications from Woolf et al. [364], with permission from Elsevier

1.2.2 Nephric Duct Morphogenesis

Mesoderm-derived ancestors of the kidneys and ureters originate from within a narrow strip of tissue termed intermediate mesoderm (IM) which is located bilaterally on each side of the embryonic midline. IM is evident in human fetuses by week 4 of gestation based on the appearance of the nephric duct [139]. In mice, IM is detected by embryonic day 8.5 (E8.5) based on tissue-specific patterns of gene expression [76, 336]. IM extends bilaterally in an anteroposterior, or rostral-caudal, direction from the level of the twelfth somite at the embryonic midsection to the cloaca, which is a midline embryonic structure located in the embryonic hind region [139]. During week 4 of human fetal gestation (E9.0 in mice), IM is induced along its anteroposterior axis to form a paired set of single-cell-layered epithelial tubes which are the nephric ducts. Fully formed nephric ducts extend the full length of IM and deviate at its posterior end towards the midline to insert into the cloaca (see Sect. 1.2.3).

While the nephric duct is formed, surrounding intermediate mesoderm (referred to as mesenchyme) is induced to undergo epithelial transformation. This inductive process results in the sequential generation of three morphologically

unique nephrogenic primordia – the pronephros, mesonephros, and metanephros - which connect to the anterior, mid-, and posterior sections of the nephric duct, respectively (Fig. 1.1) [75]. The pronephros is a primitive paired organ characterized by a single glomerular and tubular filtrative unit (Fig. 1.1a). In lower-order animals such as amphibians and fish, the pronephros functions as embryonic transient excretory а organ. Conversely, in higher-order mammals including humans, pronephric structures are transiently represented by nonfunctioning rudimentary tubules which degenerate by apoptosis [86, 286]. The mesonephros is a more sophisticated filtrative system characterized by several welldeveloped glomerular- and tubular-like structures that connect directly to the nephric duct at its midsection (Fig. 1.1b). In adult fish and amphibians, the mesonephros replaces the pronephros as the definitive filtrative organ [75]. In humans, mesonephric development begins late in the fourth week of gestation and results in the transient production of fetal urine [118, 242]. By week 5, most mesonephric tissue undergoes degeneration while the remaining tissues in males contribute to the formation of the reproductive system, including the efferent ductules of the testis, vas deferens, epididymis, and seminal vesicle. In female fetuses, the mesonephros regresses although vestigial structures may persist and are represented clinically as Gartner's duct cysts, epoophoron, and paroophoron [226]. As mesonephric degeneration takes place, IM surrounding the posterior nephric duct (termed metanephric mesenchyme) is induced to form the metanephros, which represents the nascent mammalian kidney (Fig. 1.1c). Induction of metanephric mesenchyme (MM) is dependent on outgrowth of an epithelial diverticulum from the nephric duct termed the ureteric bud (UB) which occurs at approximately week 5 of human fetal gestation (E10.5 in mice). Invasion of MM by the UB initiates a series of reciprocal inductive interactions that triggers formation of the adult mammalian kidney and ureters. Detailed descriptions of kidney and ureter morphogenesis are provided in Sects. 1.3 and 1.4.

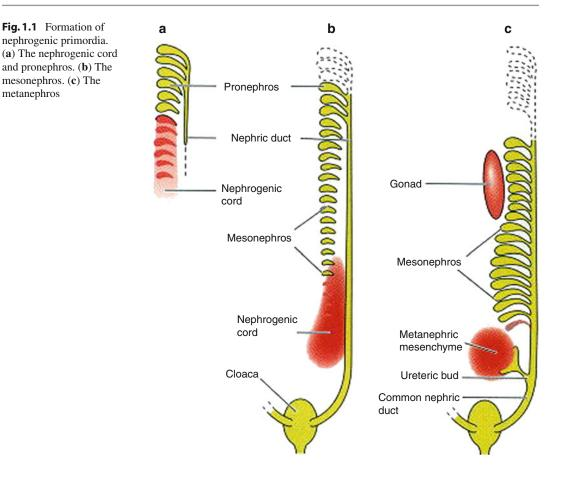

1.2.2.1 Molecular Pathways Involved in Nephric Duct Morphogenesis

Genetic studies in mice point to critical roles played by four transcription factor genes -Lhx1, Pax2, Pax8, and Osr1 - in specifying IM for kidney and ureter development. Lhx1 (Lim homeobox protein 1) encodes a member of the Lim family of homeodomain proteins which are essential to forming anterior embryonic structures [311]. Pax2 and Pax8 are paired box domain DNA-binding proteins which function as master regulators of tissue development in several organ systems, including kidney [26]. Lhx1, Pax2, and Pax8 mRNAs are among the earliest gene transcripts detected in IM [26]. All three genes ultimately show mRNA expression in nephric duct cells, and their functions are essential to normal nephric duct formation. Mice lacking *Lhx1* function fail to form nephric ducts [336], whereas mice homozygous for a null *Pax2* mutation form posteriorly truncated nephric ducts [34, 335]. Combined inactivation of Pax2 and Pax8 results in complete absence of the nephric duct [26], suggesting that Pax family members have overlapping functions in anterior regions of IM. Combined Pax2/8 function may be important for demarcating IM from lateral plate and paraxial mesoderm since Pax2 mRNA are exclusively detected at the boundaries of these mesodermal compartments at stages prior to nephric duct formation [336]. Expression of Pax2 and Pax8 in this region appears to be under the positive control of bone morphogenetic protein 4 (BMP4; encoded by the Bmp4 gene) which is secreted by cells in adjacent lateral plate mesoderm and in overlying ectoderm [142, 143, 236]. Negative control over these inductive interactions appears to be

provided by other as-yet undefined factors secreted by nearby somites [190].

Osr1 encodes an odd-skipped related zincfinger DNA-binding protein and is required to specify IM for kidney development [141]. *Osr1* is expressed in IM surrounding the nephric duct along its entire length and is excluded from nephric duct cells. Mice lacking *Osr1* function form nephric ducts but lack kidneys, which suggest that *Osr1* plays an important role in specifying posterior IM for kidney development.

Hox genes encode a large family of homeodomain proteins and are organized into related gene subgroups or clusters sharing functions that coordinate regional expression of other genes involved in axial patterning of a wide range of embryonic tissues [71]. Two mouse hox gene clusters - Hox4 and Hox11 - have been implicated in establishment of anterior and posterior IM cell identity, respectively, along the early embryonic AP axis. A role for Hox4 genes in promoting anterior IM cell fate is suggested by the mRNA expression pattern for Hoxb4 which is detected in early mesoderm at the anterior boundary of prospective IM [9]. The notion that Hox4 genes establish an anterior code for IM is supported by studies in cultured chick embryos which revealed an anterior shift in expression of IM-specific markers *Lhx1* and *Pax2* within chick mesoderm when the anterior limits of Hoxb4 expression were experimentally manipulated [263]. Conversely, evidence in mice suggests that Hox11 cluster genes (Hoxa11, Hoxc11, and Hoxd11) control posterior IM cell fate and promote differentiation of cells within this region along a metanephric cell lineage. In a study which involved the use of tissue-specific promoter sequences in transgenic mice to expand mesodermal expression of *Hoxd11* anteriorly into a region of IM normally fated for mesonephros development, ectopically activating Hoxd11 in this region resulted in transformation of mesonephric tubules into a more metanephric phenotype [212]. This observation suggested that Hox11 cluster genes are necessary for instructing IM cells to differentiate along a metanephric cell fate instead of a mesonephric cell fate. Hox11 genes also appear to be required for enabling

posterior IM cells to respond appropriately to inductive cues which initiate kidney and ureter development. This is revealed in compound mutant mice when either combinations of two or all three paralogous *Hox11* genes are mutated, which results in severe kidney hypoplasia or complete agenesis of kidneys and ureters, respectively [356]. In vitro, proteins encoded by Hox11 genes form a DNA-binding complex with proteins encoded by Pax2 and the Eyes absent 1 (Eya1) proteins and directly activate the expression of key metanephric regulators, glial-derived neurotrophic factor (Gdnf) and sine oculis homeobox 2 (Six2) (see Sect. 1.3.3.1) [105]. Consequently, the complete absence of kidneys and ureters in Hox11 triple mutant mice is likely due to a failure of Hox11 genes to appropriately activate the expression of other genes critical for initiating urinary tract development.

1.2.3 Urogenital Sinus Morphogenesis

The urogenital sinus is an embryonic structure which originates as a sub-compartment of the cloaca. The cloaca is an endoderm-derived transient hollow structure located midline in the embryonic hind region. It connects bilaterally with the posterior ends of the paired nephric ducts (Fig. 1.2). In humans, the cloaca is formed by the third week of fetal gestation from confluence of the allantois and hindgut [267]. The allantois precedes the umbilicus as the conduit for embryonic gas and solute exchange with the placenta, while the hindgut ultimately forms distal colonic structures including the rectum and the upper part of the anal canal. Between weeks 6 and 7, the cloaca is subdivided into dorsal and ventral chambers by a fold of mesodermal tissue which projects into the cloacal cavity and creates a transverse ridge known as the cloacal septum (also known as the urorectal septum; Fig. 1.2a). The dorsal chamber generates the anorectal canal which communicates with the hindgut and ultimately develops into the rectum and anus. The ventral chamber forms the urogenital sinus which is connected at its anterior end to the allantois via