# Diagnosis and Management of Head and Face Pain

A Practical Approach

James Y. Suen Erika Petersen Editors



Diagnosis and Management of Head and Face Pain

James Y. Suen • Erika Petersen Editors

# Diagnosis and Management of Head and Face Pain

A Practical Approach



Editors
James Y. Suen
Department of Otolaryngology-HNS
University of Arkansas for
Medical Sciences
Little Rock, AR
USA

Erika Petersen
Department of Neurosurgery
University of Arkansas for
Medical Sciences
Little Rock, AR
USA

ISBN 978-3-319-90998-1 ISBN 978-3-319-90999-8 (eBook) https://doi.org/10.1007/978-3-319-90999-8

Library of Congress Control Number: 2018948146

© Springer International Publishing AG, part of Springer Nature 2018

This work is subject to copyright. All rights are reserved by the Publisher, whether the whole or part of the material is concerned, specifically the rights of translation, reprinting, reuse of illustrations, recitation, broadcasting, reproduction on microfilms or in any other physical way, and transmission or information storage and retrieval, electronic adaptation, computer software, or by similar or dissimilar methodology now known or hereafter developed.

The use of general descriptive names, registered names, trademarks, service marks, etc. in this publication does not imply, even in the absence of a specific statement, that such names are exempt from the relevant protective laws and regulations and therefore free for general use.

The publisher, the authors and the editors are safe to assume that the advice and information in this book are believed to be true and accurate at the date of publication. Neither the publisher nor the authors or the editors give a warranty, express or implied, with respect to the material contained herein or for any errors or omissions that may have been made. The publisher remains neutral with regard to jurisdictional claims in published maps and institutional affiliations.

Printed on acid-free paper

This Springer imprint is published by the registered company Springer International Publishing AG, part of Springer Nature

The registered company address is: Gewerbestrasse 11, 6330 Cham, Switzerland

To our residents, nurses, and assistants who work with me—without their help, I could not do what I do to help patients. And to my family: Karen, Brent and Constance, Tiffany, Bradley and Jessica, Brennan, and to my wonderful grandchildren, Sophia, Vivian, and Ethan James. They are my joy outside of work! James Y. Suen

To my husband, Shane Estep, my partner and love.

To my son Ethan, who teaches me to look at the puzzles of life with fresh curiosity. To my sister, Aili, and my father, Karl, and all my family for all their support and love. In loving memory of Elisabeth Saranec Petersen, who launched me on the way. Erika Petersen

### **Preface**

Millions of people throughout the world suffer with pain of the face and head. The costs of these problems are tremendous and include medical treatment, lost wages, and lost productivity. Problems with opioid addiction and the emotional distress existing in patients and their families are often under-recognized in these patients.

Many physicians do not like dealing with patients who have facial and head pain, because they feel they have little to offer them except medications. With the opioid crisis in the United States, physicians are becoming reluctant to prescribe narcotics, even when many times these may be the only drugs that help patients tolerate their pain. Patients with uncontrolled facial and head pain are desperate and feel helpless, and often the clinicians treating them are limited in the possible treatment options to consider.

We accepted the task of editing this textbook on the treatment of facial and head pain because we know there are many options for treating these patients besides medications, such as narcotics. As a head and neck surgeon, I have seen many patients with severe pain from cancer or trauma. Rather than sending these patients to other physicians, I would think of ways to try to stop pain in these patients. Dr. Petersen, in her neurosurgical practice, has also seen patients whose options required exploring less familiar alternatives to address refractory symptoms. With this experience, we have seen and operated on most nerves innervating the head and neck. This has proven to be an advantage in knowing where the cranial and cervical nerves are located and what areas they innervate. We have found that doing nerve blocks and/or removing the peripheral nerves has helped many patients with face and head pain. In some instances, the appropriate neurosurgical, neuromodulation, or dental procedure has been the key.

Because of this success in helping patients with face and head pain, we have had many referrals from neurologists, neurosurgeons, pain specialists, and dentists. This has given us a major learning experience over the past 10 years, and sharing this experience can give guidance to other clinicians on how to manage patients with face and head pain.

The treatment of head and face pain benefits from a multidisciplinary approach. Similarly, we have gathered a group of experts from multiple specialties—neurology,

viii Preface

neurosurgery, anesthesiology, interventional pain, psychiatry, psychology, dentistry, otolaryngology, plastic surgery, neuroradiology, radiation oncology—to contribute to this textbook. We have tried to make this as comprehensive as possible and as practical as possible.

From our experience, we feel that the majority of face and head pain is the result of problems with the peripheral nerves of the trigeminal nerve and the cervical nerves. Most of these nerves are accessible for nerve blocks, or for decompression or resection, when indicated. Diagnosis depends on a good knowledge of anatomy of the nerves innervating the head and face, and on the understanding of the differential diagnosis based on obtaining a good history. The key to treatment is arriving at the correct diagnosis.

This textbook is divided into four parts. The first part covers the clinical fundamentals: etiology, pathophysiology, anatomy, and nomenclature. The second part covers evaluation and diagnosis, where diagnostic nerve blocks are discussed in detail. These blocks should be considered a crucial part of the evaluation. The third part discusses management and treatment options, and the fourth part presents representative clinical cases and the management. Overall there are 42 chapters which give a comprehensive overview of face and head pain.

We hope this textbook gives clinicians a systematic approach to treating face and head pain. It reviews the more standard methods of treatment and introduces some newer methods.

Little Rock, AR, USA Little Rock, AR, USA James Y. Suen Erika Petersen

# Acknowledgments

We wish to thank all the contributors who took time from their busy practices to write chapters. This group of contributors, who are each considered experts in their field, helped to make this a comprehensive textbook on facial and head pain. This was a team effort that we hope will provide the reader with new insights to the diagnosis and treatment of face and head pain.

Also we want to thank Leslie Norris who did the medical illustrations for our chapters. Our special thanks goes to Joni Fraser, Development Editor at Springer Publishers, who provided wonderful assistance throughout this effort.

We would like to thank all those clinicians who have influenced our practice and specifically our approach to head and facial pain.

Finally, we offer our gratitude to patients that we have treated over the years who suffer with head and face pain. Thank you for trusting us to find treatments for you. We hope this textbook will offer hope and treatment to all patients who suffer from similar conditions.

# **Contents**

Par	t I Clinical Fundamentals	
1	Applied Neuroanatomy of the Face and Head	3
2	Etiology of Head Pain	13
3	Pathophysiology of Head and Facial Pain	21
4	Nomenclature and Differential Diagnosis	31
Par	t II Evaluation and Diagnosis	
5	<b>History and Physical Examination</b> James Y. Suen	53
6	<b>Imaging Approach for the Diagnosis of Head and Face Pain</b>	59
7	Psychological Assessment in the Context of Head and Facial Pain	69
8	<b>Diagnosis of Orofacial Pain of Dental Origin</b>	95
9	Diagnostic Nerve Blocks  James Y. Suen and Chelsey Smith	103
10	Interventional Approach to the Diagnosis of Head and Face Pain	119

xii Contents

Par	t III Management and Treatment	
11	Medical Management of Head and Face Pain	125
12	Management of Pain of Oral-Dental Origin: An Evidence-Based Approach John K. Jones	153
13	Therapeutic Nerve Blocks  James Y. Suen and Chelsey Smith	161
14	Botox for Migraine Headaches and Facial Pain	171
15	Psychological and Psychiatric Treatment of Chronic Head and Face Pain  Taylor E. Rush and Harold W. Goforth	187
16	Acupuncture in the Management of Head and Neck Pain: An Introduction. Anthony F. Jahn	199
17	<b>Gamma Knife Radiosurgery for Trigeminal Neuralgia</b> José A. Peñagarícano	209
18	Percutaneous Procedures for Trigeminal Neuralgia	221
19	Microvascular Decompression of the Trigeminal Nerve for Trigeminal Neuralgia	235
20	Advanced Neurosurgical Interventions.  Sharona Ben-Haim, Ahmed M. Raslan, and Andre Machado	251
21	Surgical Management of Migraines  Eric J. Wright and William G. Austen Jr.	261
22	Vestibular Migraine Matthew D. Cox, Julien Arden Norton, and John L. Dornhoffer	271
23	Peripheral Nerve Stimulation for Head and Face Pain	289
24	Neuromodulation for Trigeminal Autonomic Cephalalgias	313

Contents xiii

Par	t IV Representative Clinical Cases	
25	Clinical Case of Type I Trigeminal Neuritis	331
26	Representative Clinical Cases: Atypical Trigeminal Neuralgia, Type 2 Byron Hills and Jonathan P. Miller	335
27	Trigeminal Nerve Pain, V1 Distribution:  Representative Case  James Y. Suen and Chelsey Smith	341
28	Representative Clinical Case: Trigeminal Nerve Pain—V-2 Distribution James Y. Suen and Chelsey Smith	345
29	V-3 Pain: Representative Clinical Case.  James Y. Suen and Chelsey Smith	351
30	<b>Temporomandibular Pain Case Presentation</b> . John K. Jones and James Y. Suen	357
31	Pain of Dental Origin	361
32	Pain from Nasal Origin: Clinical Case	365
33	Post Herpes Zoster Neuritis	371
34	Bilateral Face and Head Pain Chelsey Smith and James Y. Suen	375
35	Anesthesia Dolorosa  Joshua M. Rosenow	381
36	<b>Facial Pain Treated with Stellate Ganglion Block</b> Jordan Taylor MacNeil and Johnathan H. Goree	385
<b>37</b>	Nonsurgical Management of Migraine	391
38	<b>Surgical Techniques of Migraine Surgery</b> Eric J. Wright and William G. Austen Jr.	403
39	<b>Representative Clinical Case: Occipital Neuralgia</b> Michael D. Staudt and Jennifer A. Sweet	409

xiv	Contents

40	<b>Head and Neck Cancer Pain: A Case Study</b>	417
41	Cervical Plexus Pain Case Report. Chelsey Smith and James Y. Suen	421
42	<b>Head Pain in Pediatrics</b>	425
Ind	ex	439

### **Contributors**

**Vikas Agarwal, MD** Department of Radiology, University of Pittsburgh Medical Center, Pittsburgh, PA, USA

**Ruben G. Alexander, MD** Department of Anesthesiology, Emory University School of Medicine, Atlanta, GA, USA

**William G. Austen Jr., MD** Division of Plastic and Reconstructive Surgery, Harvard Medical School, Massachusetts General Hospital, Boston, MA, USA

**Sharona Ben-Haim, MD** Department of Neurosurgery, University of California San Diego, La Jolla, CA, USA

William J. Binder, MD Department of Head and Neck Surgery, University of California-Los Angeles, Los Angeles, CA, USA

David Geffen School of Medicine, Los Angeles, CA, USA

**Andrew Blitzer, MD, DDS** Department of Otolaryngology-Head and Neck Surgery, Columbia University College of Physicians and Surgeons, New York, NY, USA

Department of Otolaryngology, Icahn School of Medicine at Mt. Sinai, New York, NY, USA

New York Center for Voice and Swallowing Disorders, New York, NY, USA

Rutgers New Jersey Medical School, Newark, NJ, USA

Head and Neck Surgical Group, New York, NY, USA

**Tyler Burns, MD** Department of Anesthesiology, University of Arkansas for Medical Sciences, Little Rock, AR, USA

**Tsinsue Chen, MD** Victor Horsley Department of Neurosurgery, National Hospital of Neurology and Neurosurgery, London, UK

Division of Neurosurgery, Barrow Neurological Institute, St. Joseph's Hospital and Medical Center, Phoenix, AR, USA

xvi Contributors

Leanne R. Cianfrini, PhD The Doleys Clinic, Birmingham, AL, USA

**Shannon W. Clark, MD** Department of Neurological Surgery, Thomas Jefferson University, Philadelphia, PA, USA

**Matthew D. Cox, MD** Division of Otology/Neurotology, Department of Otolaryngology/Head and Neck Surgery, University of Arkansas for Medical Sciences, Little Rock, AR, USA

**John Diaz Day, MD** Department of Neurosurgery, University of Arkansas for Medical Sciences, Little Rock, AR, USA

Daniel M. Doleys, PhD The Doleys Clinic, Birmingham, AL, USA

**Yuanxu Dong, MD** Department of Pediatric Anesthesiology, Arkansas Children's Hospital, Little Rock, AR, USA

**John L. Dornhoffer, MD** Division of Otology/Neurotology, Department of Otolaryngology/Head and Neck Surgery, University of Arkansas for Medical Sciences, Little Rock, AR, USA

**Christopher S. Fiedorek, Md, MTh** Department of Anesthesiology, University of Arkansas for Medical Sciences, Little Rock, AR, USA

**Ryan T. Fitzgerald, MD** Department of Radiology, University of Arkansas for Medical Sciences, Little Rock, AR, USA

**Harold W. Goforth, MD** Lerner College of Medicine, Cleveland Clinic Foundation, Center for Neurological Restoration, Section of Headache Medicine, Cleveland, OH, USA

Center for Neurological Restoration, Neurological Institute, Cleveland Clinic, Cleveland, OH, USA

**Johnathan H. Goree, MD** Department of Anesthesiology, University of Arkansas for Medical Sciences, Little Rock, AR, USA

**Matthew Helton, MD** Department of Neurosurgery, University of Arkansas Medical Sciences, Little Rock, AR, USA

**Byron Hills, MD** Department of Neurosurgery, University Hospitals Cleveland Medical Center, University Heights, OH, USA

**Anthony F. Jahn, MD** Professor of Clinical Otolaryngology, Icahn School of Medicine at Mount Sinai, New York, NY, USA

**John K. Jones, MD, DMD** Department of Otolaryngology/Head and Neck Surgery/Oral and Maxillofacial Surgery, University of Arkansas for Medical Sciences, Little Rock, AR, USA

**Rachel Kaye, MD** New York Center for Voice and Swallowing Disorders, New York, NY, USA

Rutgers New Jersey Medical School, Newark, NJ, USA

Contributors xvii

**Andre Machado, MD, PhD** The Cleveland Clinic, Center for Neurological Restoration, Cleveland, OH, USA

**Jordan Taylor MacNeil, Bachelor of Science (Hon), MD** Department of Anesthesiology, University of Arkansas for Medical Sciences, Little Rock, AR, USA

**Manjit Matharu, BSc, MBChB, PhD** Department of Neurology, National Hospital of Neurology and Neurosurgery, London, UK

UCL Institute of Neurology and The National Hospital for Neurology and Neurosurgery, Headache Group, London, UK

**Jonathan P. Miller, MD** Department of Neurological Surgery, University Hospitals Cleveland Medical Center, Case Western Reserve University, Cleveland, OH, USA

**Julien Arden Norton, MD** Department of Otolaryngology/Head and Neck Surgery, University of Arkansas for Medical Sciences, Little Rock, AR, USA

**Trusharth Patel, MD** Division of Pain Medicine, Department of Anesthesiology, Emory University School of Medicine, Atlanta, GA, USA

**José A. Peñagarícano, MD** Department of Radiation Oncology, University of Arkansas for Medical Sciences, Little Rock, AR, USA

**Erika A. Petersen, MD** Department of Neurosurgery, University of Arkansas for Medical Sciences, Little Rock, AR, USA

**Ahmed M. Raslan, MD, FAANS** Department of Neurological Surgery, OHSU, Portland, OR, USA

Maricruz Rivera, PhD Case Western Reserve University, School of Medicine, Cleveland, OH, USA

**Joshua M. Rosenow, MD** Department of Neurosurgery, Northwestern Memorial Hospital, Chicago, IL, USA

**Taylor E. Rush, PhD** Center for Neurological Restoration, Neurological Institute, Cleveland Clinic, Cleveland, OH, USA

**Nathaniel M. Schuster, MD** Center for Pain Medicine, Department of Anesthesiology, University of California, San Diego, La Jolla, CA, USA

**Ashwini Sharan, MD, FACS** Department of Neurological Surgery, Thomas Jefferson University, Philadelphia, PA, USA

**Vinita Singh, MD** Department of Anesthesiology, Emory University School of Medicine, Atlanta, GA, USA

**Konstantin V. Slavin, MD** Department of Neurosurgery, University of Illinois at Chicago, Chicago, IL, USA

Chelsey Smith, MD ENTcare, Dothan, AL, USA

xviii Contributors

**Boris Spektor, MD** Department of Anesthesiology, Emory University School of Medicine, Atlanta, GA, USA

**Michael D. Staudt, MD, MSc** Department of Neurological Surgery, Case Western Reserve University, University Hospitals Cleveland Medical Center, Cleveland, OH, USA

**Natalie Strickland, MD** Department of Anesthesiology, University of Arkansas Medical Sciences, Little Rock, AR, USA

**James Y. Suen, MD** Department of Otolaryngology—Head and Neck Surgery, University of Arkansas for Medical Sciences, Little Rock, AR, USA

**Jennifer A. Sweet, MD** Department of Neurosurgery, Case Western Reserve University, University Hospitals Cleveland Medical Center, Cleveland, OH, USA

**Rabia Tari, MD** Department of Neurosurgery, University of Illinois at Chicago, Chicago, IL, USA

**Taylor Anne Wilson, MD, MS** Department of Neurosurgery, University of Arkansas for Medical Sciences, Little Rock, AR, USA

**Eric J. Wright, MD** Division of Plastic and Reconstructive Surgery, Department of Surgery, University of Arkansas for Medical Sciences, Little Rock, AR, USA

**Chengyuan Wu, MD, MSBmE** Department of Neurological Surgery, Thomas Jefferson University, Philadelphia, PA, USA

**Ludvic Zrinzo, MD, PhD, FRCS** Victor Horsley Department of Neurosurgery, National Hospital of Neurology and Neurosurgery, London, UK

Unit of Functional Neurosurgery, Department of Movement Disorders, UCL Institute of Neurology, University College London, London, UK

# Part I Clinical Fundamentals

# Chapter 1 **Applied Neuroanatomy of the Face** and Head



Chelsey Smith and James Y. Suen

### Introduction

Comprehensive knowledge of the neuroanatomy of the head, neck, and face is paramount to the treatment of pain located in these areas. In the arenas of both otolaryngology and neurosurgery, we encounter these nerves and their landmarks daily just by the nature of our surgical expertise, and this becomes a valuable tool when evaluating and treating the facial and head pain patient. When facial and head pain is seen through the lens of anatomy rather than the serpentine tunnel of conditions of chronicity, the assessments and plans become more efficient and concise. It can even eliminate the use of imaging modalities, including ultrasound (often used to aid in finding peripheral nerves for nerve injections). Knowing the nerve anatomy can help the physician determine the nerves which may be triggering the patient's pain or headache on the initial visit.

### Overview of the Head, Face, and Neck Dermatomes

Three specific nerve groups are the treatment focus for facial and head pain: the trigeminal nerve, the upper cervical plexus, and the greater occipital nerve. Comprehension of these three neuroanatomical structures allows for diagnostic and

C. Smith ENTcare, Dothan, AL, USA

J. Y. Suen (⊠)

Department of Otolaryngology—Head and Neck Surgery, University of Arkansas for Medical Sciences, Little Rock, AR, USA

e-mail: suenjamesy@uams.edu

4 C. Smith and J. Y. Suen

potentially therapeutic pain relief in all head and face dermatome distributions. Knowing the dermatomes will aid in determining a patient's "trigger" point(s) and localizes pain distribution so that a specific nerve(s) can be targeted for therapy. It is simple mapping that both the patient and the physician can refer.

Figure 1.1 depicts the dermatomes of the head and neck. The three anterior zones correlate with the distal sensory nerve innervations of the three trigeminal nerve divisions. The upper cervical plexus dermatome is depicted by the region from the upper anterior neck around the lower earlobe and over the parotid and angle of jaw areas. Lastly, the greater occipital nerve supplies the posterior scalp from the vertex of the skull down to the upper posterior neck.

Each of these three anatomical positions will be described in the following text. It is important to understand that pain in one nerve dermatome distribution can cause pain in the other branches of that division and even into the other divisions. Also pain in the trigeminal nerve branches can trigger pain in the lesser or greater occipital nerves through a connection in the brain stem called the trigeminocervical complex, and vice versa, the occipital nerve pain can trigger trigeminal nerve pain.

### **Trigeminal Nerve**

The trigeminal nerve arises from the Pons and goes into Meckel's cave in the cavernous sinus where the trigeminal ganglion is located. This ganglion contains the cell bodies for the afferent sensory nerve fibers of the trigeminal nerve's three divisions, the ophthalmic, the maxillary, and the mandibular divisions, commonly referred to as V1, V2, and V3 [1].

It is important to know the branches of each of these three divisions and where they innervate the face and head (Fig. 1.2).

The first division, V1, is the ophthalmic branch. It enters the orbit through the superior orbital fissure and has several nerves to eye structures, to the internal upper nose, and then further divides into the supraorbital, supratrochlear, and infratrochlear nerve branches as it exits the orbit. *The supraorbital nerve* exits the orbit through the supraorbital notch or foramen, and it supplies the upper eyelid and the ipsilateral forehead to the vertex of the scalp. The notch or foramen can be a place where the supraorbital nerve can be compressed. A notch occurs about 83% of the time and is usually encircled by a ligamentous fascial band which encircles the nerve [2]. The *supratrochlear nerve* exits at the superior-medial part of the orbit near the bridge of the nose and supplies the skin of the forehead near the midline (Fig. 1.3). Pain in V1 can be in the eyelid, the forehead, or the top of the head and can trigger headaches, commonly diagnosed as migraine headaches.

The *infratrochlear nerve* supplies the skin over the bridge of the nose and the medial part of the lower eyelid.

The second division, V2, is the maxillary branch, and it is primarily sensory in function. It is more complex and takes more study to understand the innervation and where pain from V2 can elicit. The main nerve of V2 is the *infraorbital nerve* which

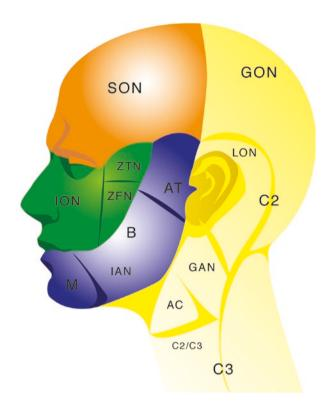

**Fig. 1.1** Dermatomes of the trigeminal nerves to the face and of the upper cervical plexus and greater occipital nerves to the back of the head and upper neck. Orange ophthalmic division of trigeminal; green maxillary division of trigeminal; purple mandibular division; yellow upper cervical plexus and greater occipital nerves

goes in a groove in the floor of the orbit and exits through the infraorbital foramen and supplies the midface. There are two other branches of this nerve which are important to know. One is the *posterior superior alveolar nerve* (Fig. 1.2) which comes off the V2 after it exits the foramen rotundum and wraps around the posterior-lateral wall of the maxilla where it enters the underlying bone and innervates the posterior upper teeth. It is common for pain in this nerve to be diagnosed as dental pain and result in dental extractions with no pain relief.

The second important branch is the *zygomaticotemporal nerve* (ZTN) which leaves the infraorbital nerve in the floor of the orbit and goes into the zygoma bone and exits just lateral to or through the bone of the lateral orbital rim and goes to the anterior temporalis muscle area (Fig. 1.3). The foramen where the ZTN exits the zygoma is about 7 mm lateral to the lateral orbital rim and about 8 mm cranial to the lateral canthus. It goes into the temporalis muscle or just superficial to it. Sometimes the ZTN comes out just lateral to the lateral orbital rim. Pain in this nerve is quite common and can cause temporal headaches which are commonly called migraine headaches.

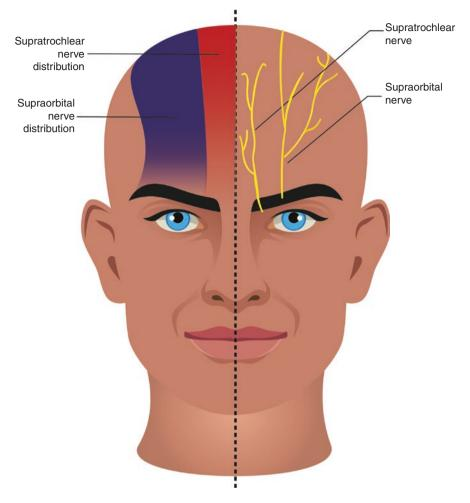

Fig. 1.2 The trigeminal nerve ganglion with the three major divisions: ophthalmic, maxillary, and mandibular

The third division, V3, is called the mandibular branch (Fig. 1.2), and it has both sensory and motor function. The motor part supplies the muscles of mastication. The sensory branches go to three main areas: *the lingual nerve* to the tongue, the *inferior alveolar nerve* into the mandible in the ascending ramus and supplying the lower jaw teeth and exiting the mental foramen to supply the chin and lower lip, and the third branch, the *auriculotemporal nerve* (*ATN*), which exits just posterior to the mandibular condyle and goes superiorly to the area of the temple and above the ear (Fig. 1.1). Pain can occur in one or all of these branches. We feel the auriculotemporal nerve can also trigger migraine headaches.

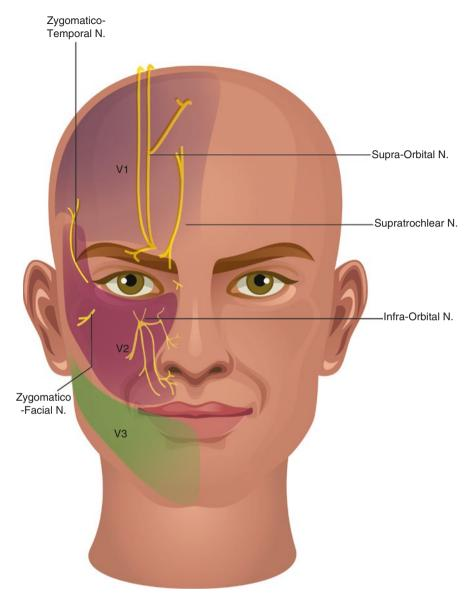

**Fig. 1.3** The supraorbital and supratrochlear nerves innervate the forehead to the vertex of the scalp. This also illustrates the location of the zygomaticotemporal nerve branch of the maxillary division of the trigeminal nerve

### **Upper Cervical Plexus**

Neuritis originating from the upper cervical plexus is commonly encountered during the work-up of the head and neck pain patient. Consisting of both motor (ansa cervicalis) and sensory components, its distal reaches are wide and disperse. For the purposes 8 C. Smith and J. Y. Suen

of this chapter, the focus will be on the sensory portions only [2]. Origins for the cervical plexus begin deep to the sternocleidomastoid muscle (SCM) formed by the ventral rami of C2, C3, and C4. After emanating from deep to the SCM, the sensory branches route just above the midpoint of the posterior border of the SCM and then scatter to their distal destinations. *Branches of the upper cervical plexus nerves include the lesser occipital, greater auricular, and the transverse cervical nerves* (Fig. 1.4).

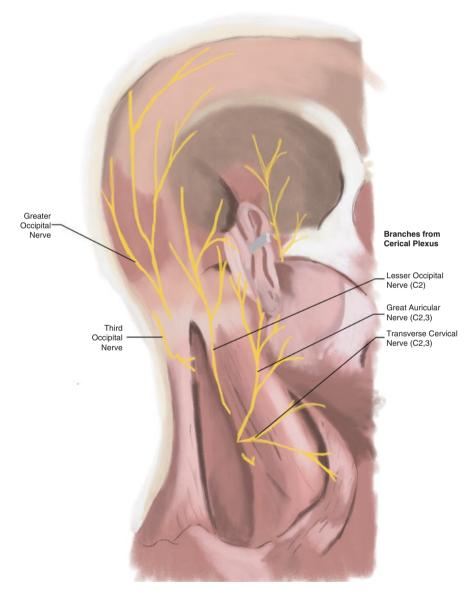

Fig. 1.4 Upper cervical plexus nerves include the lesser occipital, greater auricular, and transverse cervical nerves from C2 to C3

It is important to understand the anatomical location at which the nerves emerge from the posterior border of the SCM as this is the location for insertion of the needle for clinical nerve blocks. We use the definition of "Erb's point" to aid in localizing the site of emergence as being approximately halfway between the mastoid process and the clavicle along the posterior edge of the SCM. From this point, 1–2 cm superior to this location along the posterior border of the SCM is considered Erb's point. This is considered the "sweet spot" for cervical plexus nerve blocks and is where the main branches of the upper cervical plexus are in close proximity before they separate and go to different areas (Fig. 1.4).

Lesser Occipital Nerve: the lesser occipital nerve is a sensory nerve that is derived from the ventral rami of C2 and C3. After passing over the posterior border of the SCM muscle, it usually ascends along the posterior border of the SCM but may go deep to the muscle and surface over the mastoid process and supplies sensory innervation posterior to the ear, and up to the temple area above the ear. This is important to know because pain above the ear can be related to the lesser occipital nerve.

Greater Auricular Nerve: ventral rami C2 and C3 also give rise to the greater auricular nerve fibers. Exiting the posterior border of the SCM, this nerve proceeds toward the lower earlobe as it crosses the SCM. It innervates the lower part of the ear, the skin overlying the tail of the parotid gland and over the angle of the mandible (Fig.1.4).

*Transverse Cervical Nerve*: similar to the lesser occipital and greater auricular nerves, the transverse cervical nerve also arises from the C2 and C3 ventral rami. After passing over the posterior border of the SCM, it continues anteriorly in a horizontal fashion and innervates the skin along the jaw line.

### **Greater Occipital Nerve**

The greater occipital nerve can be a common source for severe head and neck pain, frequently described as "tension headaches" [3]. Fortunately, it is easily accessible for clinical treatment. The dorsal ramus of C2 is the source of this nerve. It pierces the suboccipital triangle between the obliquus capitis inferior muscle and the semispinalis capitis muscle. As it ascends superficial to the semispinalis and deep to the trapezius, it eventually pierces through the superior portion of the trapezius at the level of the nuchal line [4] (Fig. 1.4). The nuchal line is an excellent landmark for finding the appropriate latitude of the greater occipital nerve and where it begins its course into the subcutaneous scalp. Other helpful landmarks include the posterior midline sulcus of the neck and the occipital protuberance (Fig. 1.5). From this midline site, the occipital nerves can be found approximately 1.5–2.5 cm laterally. Once the greater occipital nerve commences its subcutaneous course, it ascends and innervates the skin of the posterior scalp to the level of the vertex.

10 C. Smith and J. Y. Suen

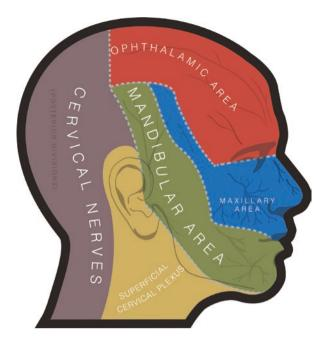

Fig. 1.5 The terminal branches of the greater occipital nerves and the lesser occipital nerves in relationship to the occipital protuberance and mastoid landmarks

### **Conclusion**

The trigeminal nerve, the upper cervical plexus nerves, and the greater occipital nerves are the primary nerves which causes head and face pain. It is important to learn the dermatomes that these nerves innervate. All these nerves are accessible in multiple ways for pain treatment modalities. This will be the focus of the remaining portions of this text.

The sensory neuroanatomy of the head and neck is unparalleled in its detail and elegance, but when dissected down to its fundamentals, it can be a straightforward way to think about the diagnosis and treatment of facial pain. Concise medical comprehension of these nerves and dermatomes can be the intersection between physician assessment and patient understanding, leading to satisfying clinical encounters concerning head and face pain. Anatomic knowledge is a pillar of punctual and accurate diagnosis in this arena.

### References

- Norton NS. Netter's head and neck anatomy for dentistry. 2nd ed. Amsterdam: Elsevier. p. 176–8.
- Fallucco M, Janis JE, Hagan RR. The anatomical morphology of the supraorbital notch: clinical relevance to the surgical treatment of migraine headaches. Plast Reconstr Surg. 2012;130:1227–33.