# Vasculature of the Brain and Cranial Base

**Variations in Clinical Anatomy** 

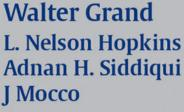

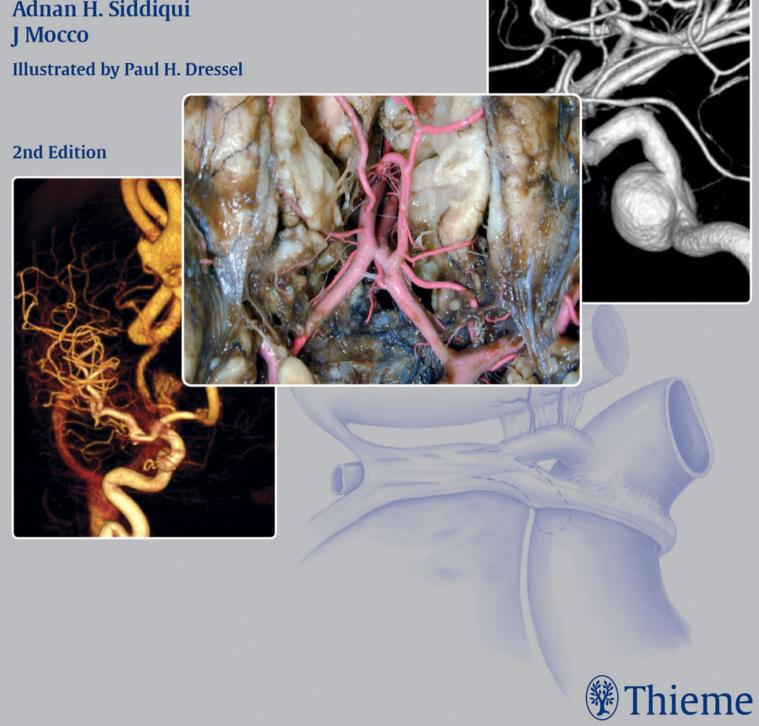



### Vasculature of the Brain and Cranial Base

#### **Variations in Clinical Anatomy**

2nd Edition

#### Walter Grand, MD

Clinical Professor of Neurosurgery and Anatomical Sciences Department of Neurosurgery School of Medicine and Biomedical Sciences University at Buffalo Buffalo, New York

#### L. Nelson Hopkins III, MD

Distinguished Professor and Chairman, Neurosurgery and Radiology University at Buffalo Founder, Gates Vascular Institute and Jacobs Institute Buffalo, New York

#### Adnan H. Siddiqui, MD

Vice-Chairman and Professor
Director of Neuroendovascular Fellowship
Director of Research
Department of Neurosurgery
University at Buffalo
Director of Neurosurgical Stroke Service, Kaleida Health
Director, Training and Education, Jacobs Institute
Buffalo, New York

#### J Mocco, MD, MS

Professor and Vice-Chair for Education Director, The Cerebrovascular Center Department of Neurological Surgery Mount Sinai Health System New York, New York

352 illustrations

Thieme New York • Stuttgart • Delhi • Rio de Janeiro Executive Editor: Timothy Hiscock
Managing Editor: Elizabeth Palumbo
Director, Editorial Services: Mary Jo Casey
Production Editor: Kenneth L. Chumbley

International Production Director: Andreas Schabert Senior Vice President, Editorial and E-Product Development:

Vera Spillner

International Marketing Director: Fiona Henderson International Sales Director: Louisa Turrell Director of Sales, North America: Mike Roseman

Senior Vice President and Chief Operating Officer: Sarah Vanderbilt

President: Brian D. Scanlan

Illustrations by Paul H. Dressel

Art Design and Photography by Paul H. Dressel and Walter Grand, MD

#### Library of Congress Cataloging-in-Publication Data

Grand, Walter, author.

Vasculature of the brain and cranial base : variations in clinical anatomy / Walter Grand, L. Nelson Hopkins, Adnan Siddiqui, J Mocco. — 2nd edition.

p.; cm.

Includes bibliographical references and index.

ISBN 978-1-60406-885-6 (alk. paper) — ISBN 978-1-60406-886-3 (eBook)

I. Hopkins, L. N., author. II. Siddiqui, Adnan (Professor of neurosurgery and radiology), author. III. Mocco, J., author. IV. Title.

[DNLM: 1. Brain—blood supply—Atlases. 2. Cerebrovascular Circulation—Atlases. 3. Skull—blood supply—Atlases. WL 17] OP376

612.8'240222-dc23 2015018650

© 2016 Thieme Medical Publishers, Inc. Thieme Publishers New York 333 Seventh Avenue, New York, NY 10001 USA +1 800 782 3488, customerservice@thieme.com

Thieme Publishers Stuttgart Rüdigerstrasse 14, 70469 Stuttgart, Germany +49 [0]711 8931 421, customerservice@thieme.de

Thieme Publishers Delhi A-12, Second Floor, Sector-2, Noida-201301 Uttar Pradesh, India +91 120 45 566 00, customerservice@thieme.in

Thieme Publishers Rio de Janeiro, Thieme Publicações Ltda. Edifício Rodolpho de Paoli, 25º andar Av. Nilo Peçanha, 50 – Sala 2508 Rio de Janeiro 20020-906, Brasil +55 21 3172 2297

Cover design: Thieme Publishing Group Typesetting by Prairie Papers, USA

Printed in India by Replika Press

54321

ISBN 978-1-60406-885-6

Also available as an e-book: eISBN 978-1-60406-886-3

Important note: Medicine is an ever-changing science undergoing continual development. Research and clinical experience are continually expanding our knowledge, in particular our knowledge of proper treatment and drug therapy. Insofar as this book mentions any dosage or application, readers may rest assured that the authors, editors, and publishers have made every effort to ensure that such references are in accordance with the state of knowledge at the time of production of the book.

Nevertheless, this does not involve, imply, or express any guarantee or responsibility on the part of the publishers in respect to any dosage instructions and forms of applications stated in the book. Every user is requested to examine carefully the manufacturers' leaflets accompanying each drug and to check, if necessary in consultation with a physician or specialist, whether the dosage schedules mentioned therein or the contraindications stated by the manufacturers differ from the statements made in the present book. Such examination is particularly important with drugs that are either rarely used or have been newly released on the market. Every dosage schedule or every form of application used is entirely at the user's own risk and responsibility. The authors and publishers request every user to report to the publishers any discrepancies or inaccuracies noticed. If errors in this work are found after publication, errata will be posted at www.thieme.com on the product description page.

Some of the product names, patents, and registered designs referred to in this book are in fact registered trademarks or proprietary names even though specific reference to this fact is not always made in the text. Therefore, the appearance of a name without designation as proprietary is not to be construed as a representation by the publisher that it is in the public domain.



This book, including all parts thereof, is legally protected by copyright. Any use, exploitation, or commercialization outside the narrow limits set by copyright legislation without the publisher's consent is illegal and liable to prosecution. This applies in particular to photostat reproduction, copying, mimeographing or duplication of any kind, translating, preparation of microfilms, and electronic data processing and storage.

# **Contents**

	Preface	vii
	Introduction	ix
1	Basic Anatomy	1
2	External Carotid Artery	21
	Internal Carotid Artery	
4	Carotid-Ophthalmic Triangle	69
5	Posterior Communicating Artery and Anterior Choroidal Artery	85
6	Middle Cerebral Artery	110
7	Anterior Cerebral and Anterior Communicating Arteries	141
8	Basilar Bifucation and Posterior Cerebral Arteries	173
9	Vertebral and Basilar Arteries	213
10	Venous Anatomy	245
	Appendix 1 Diameter of Vessels	283
	Appendix 2 Laboratory Drawing: Middle Cerebral Artery	
	Index	285

## **Preface**

The 2nd edition, as was the 1st, is based on hundreds of dissections of the brain and cranial base. It is the culmination of 40 years of my personal study of neurovascular anatomy and relies primarily on morbid anatomy. Frequently, even the most experienced neurosurgeon, cannot be sure of the precise anatomy, nor can the neuroradiologist be sure of the intricacies of the vasculature on an angiographic film. This is precisely the point! The illustrations and figures are meant to expand the "vision" of the neurosurgeon in the surgical field and sharpen the perception of the neuroradiologist, neuroendovascular interventionlist, and neurologist.

Nothing is more striking in neurovascular anatomy than the myriad varieties of branching and configuration of vessels. Even after compiling numerous variations on a vessel in the brain, one can still say that two vessels never look exactly alike. The more closely one looks at the subtleties of the vasculature of the brain, the more differences one sees. I have tried to consolidate the classifications of variations of the vasculature of the brain and cranial base and, in some cases, unavoidably had to simplify variations for clarity. The neuroendovascular correlates at the end of each chapter add a dynamic and invaluable addition to this 2nd edition text.

Walter Grand, MD Senior Author

# Introduction

This 2nd edition includes a neuroendovascular correlative section at the end of each anatomical chapter, which adds a nice clinical dimension to the anatomical atlas. This draws on the vast neuroendovascular experience of Drs. Adnan H. Siddiqui and J Mocco. The invaluable illustrations by Paul Dressel in the 1st edition of the variations of the vasculature are mostly retained in the 2nd edition. In the 2nd edition, the anatomical photographs are expanded and improved with more modern digital technical aids. Some of the anatomical photographs from the 1st edition have been deleted and replaced with improved versions. As much as possible, color photographs are used, which is an improvement over the 1st edition.

It is my firm belief that the fundamentals of microvascular anatomy and its variations are still the foundation of understanding and practicing any of the disciplines in the clinical neurosciences. Residents and students in neurosurgery, neurology, neuroradiology, and neuroendovascular interventionists should master the neurovascular anatomy as a prerequisite to performing procedures. The time to learn surgical anatomy is not at surgery or during a procedure but in the laboratory. Surgical anatomy is tedious to learn and requires repetition, but when applied clinically, one will rejoice in the knowledge.

In the 2nd edition, I again have attempted to avoid percentages of frequency, preferring to limit the terminology to "frequent," "occasional," and "rare." In addition, there is no exact size of vessels in the illustrations and figures. For this, the 2nd edition again includes the Appendix (1) for relative size of individual vessels depicted in the atlas. Magnification will give different appearances of absolute size, but the relative size of one vessel or structure to another remains the same. It is unusual to measure a vessel at surgery to identify it. Generally, each series of vascular variations is based on at least 20 multiple dissections and, in some cases, on as many as 100 repetitions. No matter how many repetitions are performed, there will always be one more variation.

One must have time, patience, and documentation. Photography is good in certain situations but should be accompanied at least by a basic drawing. There is nothing more frustrating than a high-powered photograph that is incomprehensible without a drawing. Spending time on a detailed drawing and filling in the "gaps" teaches one anatomy at each phase of the learning process (Appendix 2).

Before embarking on the vascular anatomy, one must study the normal background architecture that is the framework of the vasculature of the brain and cranial base. This involves not just a quick look at the skull or normal brain, but multiple sessions of radiographic and anatomic review of the cranial orifices and sutures, as well as the gyri and sulci of the brain. In the 2nd edition, these fundamental points are shown again in Chapter 1. Magnetic resonance images are not a substitute for viewing real brain or skull specimens.

The 2nd edition retains the principle of focused attention on visualizing the pattern, configuration, and variations of the blood supply. Frequently, a particular branch does not have a name. In certain instances, the complexity and multiplicity of the variations make naming a particular vessel problematic. Many anatomical texts do not take variations into consideration and force a rigid code of naming particular branches of a trunk vessel. Understanding patterns and variations are as important as labeling the particular vessel. The drawings are presented in a fashion that correlates as accurately as possible with an angiographic projection.

The 2nd edition again rests heavily on the wonderful artistic talents of Paul Dressel, who labored diligently to produce the original drawings, as well as the current formatting. Between the 1st and 2nd editions, many additional cadaveric brain dissections were performed by the senior author to confirm and enhance the illustrations of the 1st edition. The extensive dissections on multiple specimens would have not been possible without the support of the Department of Anatomy of the School of Medicine and Biomedical Sciences of the State University of New York at Buffalo, and Dr. Raymond Dannonhoffer, to whom we are very grateful. I am indebted to the assistance and advice of Jody Leonardo, MD, Rabih Tawk, MD, Andrea Chamczuk, MD, Gus Varnavas, MD, Russel Bartels, MD, Natasha Frangopoulos, MD, Jennifer Lin, MD, Alex Mompoint, MD, Josh Meyers, MD, the Buffalo General Foundation, John Tomaszewski, MD (Chairman of the Department of Pathology and Anatomical Sciences, at Buffalo), the Department of Pathology (Buffalo General Hospital), Lucille Miller-Balos, MD (Department of Neuropathology at BGH), Peter Ostrow, MD (Department of Neuropathology at BGH), Reid Heffner, MD (Department of Neuropathology at BGH), Raymond Dannonhoffer, PhD (Administrative Coordinator, Department of Anatomy and Cell Biology at SUNYAB), Leica Microscopes (Larry Bissell), and in memory of Louis Bakay, MD. I am also thankful for the support of the Chairman of the Department of Neurosurgery, Elad I. Levy, MD.

> Walter Grand, MD Senior Author

# **Basic Anatomy**

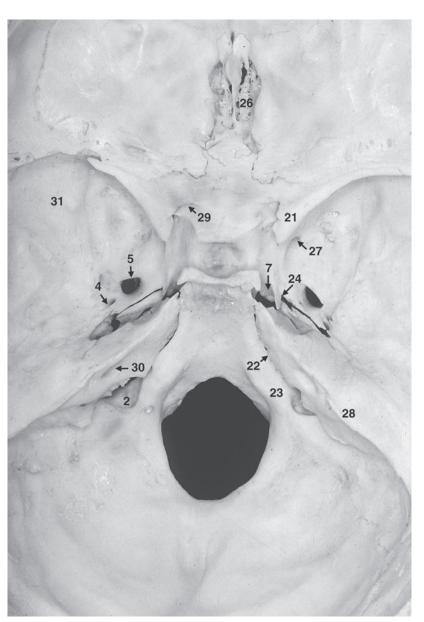

Fig. 1.1 Interior ventral view of the skull.

- 2 jugular foramen (bulb)4 foramen spinosum
- foramen ovale
- foramen lacerum
- 21 anterior clinoid
- 22 petro-occipital fissure 23 jugular protuberance 24 lingula process 26 cribiform plate 27 foramen rotundum

- 28 petrous bone
- optic foramen 29
- 30 internal auditory canal 31 temporal fossa

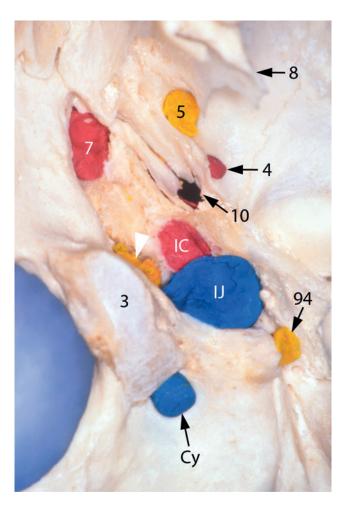

Fig. 1.2 Ventral view of the left side of the skull base.

- ., internal jugular vein IC internal carotid artery Cy condyloid venous foramen 7 foramen lacerum 5 foramen out

foramen ovale with V3
 foramen spinosum (middle meningeal artery)
 lateral pterygoid plate
 occipital condyle
 stylomastoid foramen (nerve VII)
 bony eustachian tube
 Arrow IX, X, XI nerve complex at jugular neural foramen

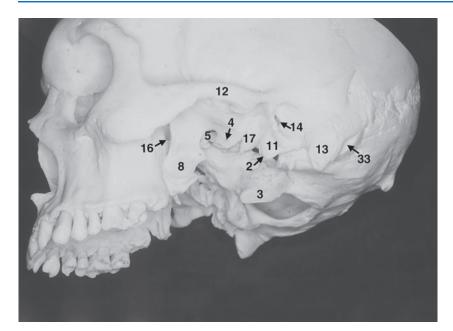

Fig. 1.3 (a) Inferior and lateral view of the skull.

- 2 jugular foramen (bulb)
- occipital condyle
- foramen spinosum
- foramen ovale
- lateral pterygoid
- tympanic plate 11
- zygomatic process
- mastoid process 13
- external auditory canal
- pterygopalatine fossa 16
- crista tympanic 17
- 33 hypoglossal foramen (nerve XII)

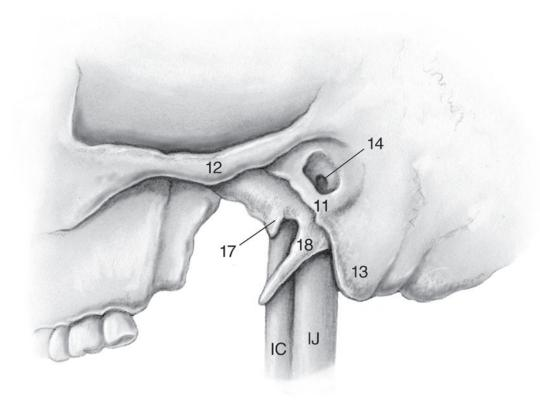

Fig. 1.3 (b) Lateral view of the left cranial base showing the relationship of the styloid process to the internal carotid artery and the internal jugular vein.

- 11 tympanic plate
- zygomatic process
- mastoid process
- external auditory canal
- crista tympanic 17
- styloid process
- internal carotid artery
- internal jugular vein